

## UC Davis

### UC Davis Previously Published Works

#### Title

MRI evaluation of axillary and intramammary lymph nodes in the postoperative period.

#### Permalink

<https://escholarship.org/uc/item/97w1f8j8>

#### Journal

The Breast Journal, 25(5)

#### Authors

Horvat, Joao

Bernard-Davila, Blanca

Martinez, Danny

et al.

#### Publication Date

2019-09-01

#### DOI


10.1111/tbj.13355

#### Copyright Information

This work is made available under the terms of a Creative Commons Attribution License, available at <https://creativecommons.org/licenses/by/4.0/>

Peer reviewed

# MRI evaluation of axillary and intramammary lymph nodes in the postoperative period

Joao V. Horvat MD<sup>1</sup> | Elizabeth A. Morris MD<sup>1</sup> | Blanca Bernard-Davila MPH, MS<sup>1</sup> |  
Danny F. Martinez BSc, MSc<sup>1</sup> | Doris Leithner MD<sup>1,2</sup> | Rosa Elena Ochoa-Albiztegui MD<sup>1</sup> |  
Sunitha B. Thakur MS, PhD<sup>1,3</sup> | Katja Pinker MD, PhD<sup>1,4</sup> 

<sup>1</sup>Department of Radiology, Memorial Sloan Kettering Cancer Center, New York, New York

<sup>2</sup>Department of Diagnostic and Interventional Radiology, University Hospital Frankfurt, Frankfurt am Main, Germany

<sup>3</sup>Department of Medical Physics, Memorial Sloan Kettering Cancer Center, New York, New York

<sup>4</sup>Division of Molecular and Gender Imaging, Department of Biomedical Imaging and Image-guided Therapy, Medical University of Vienna, Wien, Austria

## Correspondence

Katja Pinker MD, PhD, Department of Radiology, Memorial Sloan Kettering Cancer Center, 300 East 66th Street, New York, NY 10065.

Email: pinkerdk@mskcc.org

## Present address

Joao V. Horvat, Department of Radiology, University Hospital, University of São Paulo, São Paulo, Brazil

## Funding information

National Cancer Institute, Grant/Award Number: P30 CA008748; Breast Cancer Research Foundation

## Abstract

Our study aimed to evaluate if breast-conserving surgery and adjuvant treatment could affect the morphological features of axillary and intramammary lymph nodes on magnetic resonance imaging (MRI) in patients with invasive breast cancer and clinically negative axilla. In this single-center study, we retrospectively evaluated 50 patients who had (a) breast-conserving surgery, (b) clinically negative axilla, (c) preoperative MRI within 3 months before surgery, and (d) postoperative MRI within 12 months after surgery. Axillary and intramammary lymph nodes on postoperative MRI were identified and then compared with preoperative MRI by two breast radiologists with regards to the following: enlargement, cortical thickening, presence of fatty hilum, irregularity, heterogeneity, matting, and axillary lymph node asymmetry. Three hundred and two axillary and eight intramammary lymph nodes were evaluated. Enlargement and cortical thickening were seen in 5/50 (10%) patients in three axillary and two intramammary lymph nodes. None of the lymph nodes on postoperative MRI demonstrated occurrence of lack of fatty hilum, irregularity, heterogeneity, matting or axillary lymph node asymmetry. No evidence of recurrence was observed on 2-year follow-up. Lymph node enlargement and cortical thickening may be observed in a few patients in the postoperative period. Nevertheless, in patients with clinically negative axilla, these changes in morphology are often related to treatment rather than malignancy and favor short-term follow-up as an alternative to lymph node biopsy.

## KEYWORDS

breast neoplasms, lymph nodes, magnetic resonance imaging, postoperative period, recurrence

## 1 | INTRODUCTION

Nodal status in breast cancer is one of the determining factors for staging, treatment, and prognosis. Axillary lymph node (LN) dissection is the traditional surgical approach for assessment of nodal staging. In the last two decades, sentinel LN biopsy has become the method of choice for selecting patients with negative LNs in whom axillary LN dissection can be avoided, reducing the incidence of postsurgical complications.<sup>1</sup> More recently, the American College of Surgeons Oncology Group Z0011 study demonstrated that axillary LN dissection can also be avoided in patients with 1-2 positive LNs on sentinel LN biopsy if they meet certain criteria.<sup>2,3</sup> Although there are studies that demonstrate that preoperative imaging of LNs is still necessary, some authors believe that the importance of preoperative evaluation of LNs has been diminished.<sup>4-7</sup>

While these advances impact nodal staging in the preoperative setting, there is a need to also advance the assessment of LNs following breast-conserving surgery to determine the possibility of recurrence. In this setting, patients treated for breast cancer will be followed with imaging. While some patients will be followed with mammography and ultrasound only, others will also undergo magnetic resonance imaging (MRI) to rule out recurrence.<sup>8-10</sup> In comparison with ultrasound and mammography, MRI not only has a higher sensitivity for detecting recurrence in the breast but is also able to visualize some LNs that are not assessable on other modalities.<sup>11</sup>

Several studies have investigated MRI for LN assessment in breast cancer.<sup>12-24</sup> Whereas morphology may be preserved in some LNs with metastatic infiltration, benign processes like inflammatory response may also cause significant changes in LN morphology. To this date, there is no consensus in the literature about which MRI parameters should be used to raise suspicion. Nonetheless, the imaging features such as presence of enlargement, cortical thickening, lack of fatty hilum, irregular contours, matting, and axillary nodal asymmetry have been reported to be associated with malignant infiltration.<sup>15-22</sup>

Moreover, the investigation of LNs in breast cancer has mainly focused on the pretreatment setting<sup>12-24</sup> and their imaging features on MRI in the postoperative period have not been fully explored. Changes in imaging features may be benign sequelae of surgery and radiation therapy, or may be related to postsurgical complications, such as infection that can be difficult to distinguish from recurrent or metastatic disease.<sup>25</sup>

In this context, the aim of this study was to evaluate if breast-conserving surgery and adjuvant treatment affect the morphological features of axillary and intramammary LNs on MRI in patients with invasive breast cancers and negative axillae.

## 2 | MATERIALS AND METHODS

The Institutional Review Board approved this single-center Health Insurance Portability and Accountability Act compliant retrospective study and waived the requirement for patient informed consent.

### 2.1 | Patients

The institutional data base was queried for consecutive patients from January 2010 to December 2015 who matched the following criteria: (a) breast-conserving surgery for invasive breast cancer, (b) clinically negative axilla with negative sentinel LN biopsy, (c) preoperative MRI within 3 months before surgery, and (d) postoperative MRI within 12 months after surgery. Exclusion criteria were (a) poor imaging quality, (b) axillary LN dissection, and (c) neoadjuvant treatment for breast cancer. Fifty patients were included in the study with one patient presenting with bilateral breast cancer.

### 2.2 | Data analysis

The information obtained from medical records was reviewed for patient age, date and type of surgery, dates of preoperative and postoperative MRI studies, and adjuvant treatments received including radiation, chemo and hormone therapies. Preoperative and follow-up consultations and imaging reports were also reviewed for evidence of nodal metastatic disease or recurrence.

### 2.3 | Histopathology

The histopathology findings from the surgical specimens of the primary tumor were considered as the standard of reference. Reports were reviewed for tumor type and immunohistochemical receptor status, including estrogen receptor (ER), progesterone receptor (PR) and human epidermal growth factor receptor 2 (HER2). The tumors were classified into molecular subtypes via immunohistochemical surrogates.

### 2.4 | Image analysis

The preoperative and postoperative MRIs were reviewed in consensus by two radiologists (JVH and KP) specialized in breast imaging with 6 and 12 years of experience, respectively. The radiologists were blinded for clinical data. The axillary and intramammary LNs ipsilateral to the operated breast were first identified on the postoperative MRI and then compared with the preoperative MRI. LNs were evaluated on non-fat saturated T1-weighted, fat saturated T1- and T2-weighted, and contrast enhanced T1-weighted sequences regarding the following: enlargement, cortical thickening, presence of fatty hilum, irregularity, heterogeneity, matting and axillary LN asymmetry. Additionally, measurements of the long axis and the cortical thickness on the largest axillary and intramammary LNs identified in each case were done on the slice where fatty hilum was best visualized. If there was a lack of a fatty hilum, the short axis was considered as the cortical thickness.

### 2.5 | Statistical analysis

Statistical analyses were performed using SAS statistical software version 9.4 (SAS Institute, Cary, NC). Categorical variables were summarized

**TABLE 1** Patient and lesion characteristics

Characteristics of patients and lesions	N	%
Patient mean age 53 y (range, 32-74)		
Total number of patients	50	100
Patients with breast implants	2	4
Treatment received prior to postoperative MRI		
Radiation therapy	45	90
Hormone therapy	46	92
Chemotherapy	15	30
Total number of breasts with primary tumors	51	100
Histology		
Invasive ductal carcinoma	47	92.2
Invasive lobular carcinoma	4	7.8
Tumor subtype		
Luminal A	46	90.2
Luminal B	1	2.0
HER2 enriched	0	0
Basal-like	4	7.8

using frequencies and percentages for categorical variables. Continuous variables were summarized using medians and ranges. Long axis and cortical thickness of LNs were presented as mean  $\pm$  standard deviation measured in millimeters. Measurements were done on a “node-by-node” basis and bilateral nodes in the same patient were assumed to be non-correlated. We assessed differences between groups using *t* tests and the log-rank test. All tests were two sided and we considered  $P < 0.05$  to be indicative of statistically significant differences.

### 3 | RESULTS

There were 302 LNs detected in 51 axillae in 50 patients ipsilateral to the operated breast on both preoperative and postoperative MRIs with an average of 5.9 LNs per axilla (range, 2-11). Patient and

lesion characteristics are summarized in Table 1. The average time between surgery and the postoperative MRI was 224 days (range, 20-356) and the average time between the preoperative and the postoperative MRI was 247 days (range, 39-400).

#### 3.1 | Axillary lymph nodes

Visual assessment of axillary LNs demonstrated that none of the patients presented with a new lack of a fatty hilum, irregularity, heterogeneity, matting or axillary LN asymmetry on postoperative MRI in comparison with the preoperative study. In 3/50 (6%) patients, 3/302 (1%) axillary LNs presented with enlargement and cortical thickening, with an average increase of 2.0 mm in the long axis and 1.9 mm in cortical thickness. All patients had 2-year clinical follow-up with conventional imaging and one patient had an additional MRI that ruled out recurrence.

The average long axis and cortical thickness of all axillary LNs on postoperative MRIs were 11.9 mm and 3.5 mm, respectively, while on preoperative MRIs were 12.5 mm and 3.7 mm, respectively. Whereas there was no statistically significant difference in cortical thickness on postoperative MRIs in comparison with preoperative MRIs ( $P = 0.106$ ), there was a significant average reduction of 0.6 mm in the long axis observed in the postoperative MRIs ( $P = 0.029$ ). Example cases of change in morphology are depicted in Figures 1 and 2.

#### 3.2 | Intramammary lymph nodes

There were eight ipsilateral intramammary LNs detected in seven patients. Visual assessment demonstrated that none of the LNs presented a new absence of a fatty hilum, irregularity, heterogeneity, or matting on postoperative MRI compared with the preoperative study. In 2/7 (28.6%) patients, 2/8 (25%) LNs presented with enlargement and cortical thickening, with an average increase of 1.4 mm in the long axis and 1.7 mm in cortical thickness. All of these patients had 2-year clinical and imaging follow-up, including MRI, with no evidence of recurrence (Figure 3).



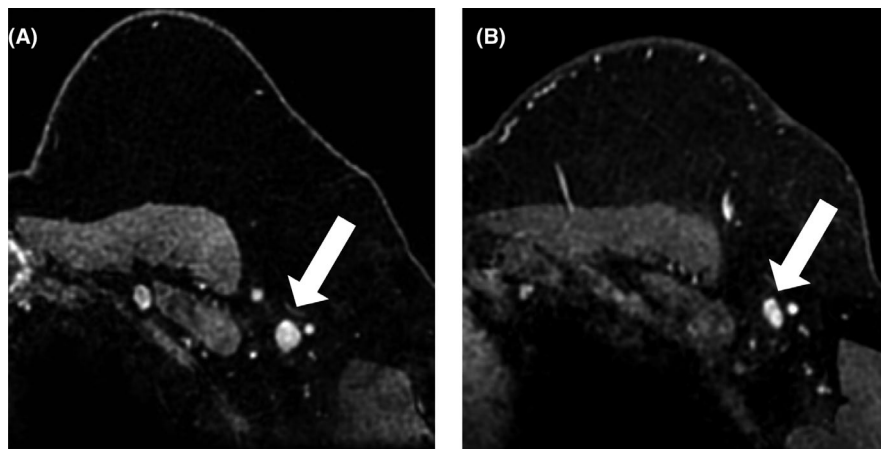

**FIGURE 1** Change in morphology of LNs: T1-weighted contrast enhanced images showing a 53-y-old woman with an axillary LN with lack of fatty hilum on preoperative MRI (A) with reduction in size on postoperative MRI (B, arrows)



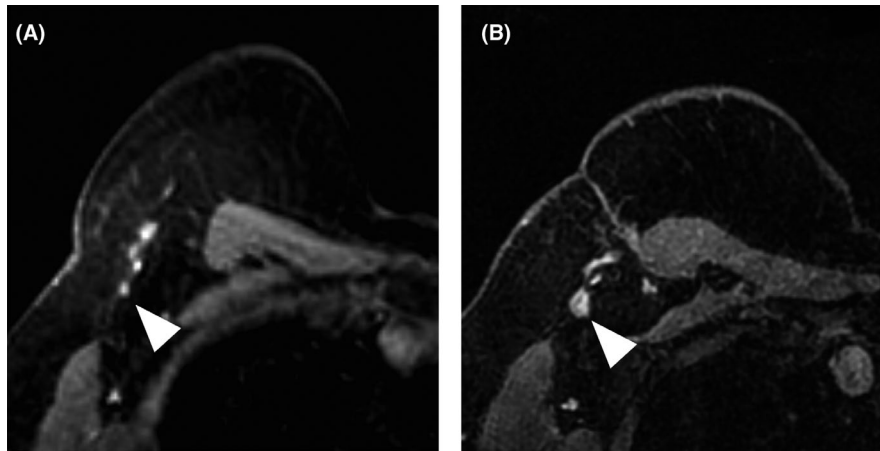

**FIGURE 2** Change in morphology of LNs: T1-weighted contrast enhanced images showing a 45-y-old woman with a small axillary LN on preoperative MRI (A) with enlargement on postoperative MRI (B, arrowheads)



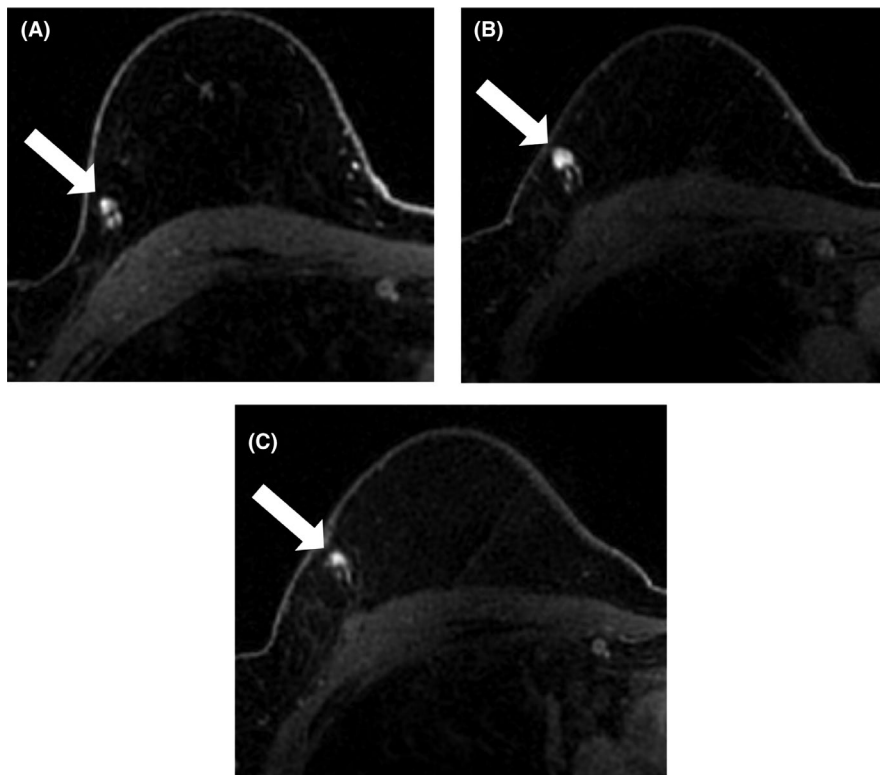

**FIGURE 3** Change in morphology of LNs: 48-y-old woman with a normal appearing intramammary LN on preoperative T1-weighted contrast enhanced image (A), presenting with enlargement on postoperative MRI (B). Follow-up MRI (C) 2 y later showed that the LN returned to its preoperative dimensions

There was no statistically significant difference in the mean long axis and the cortical thickness of intramammary LNs on postoperative MRIs in comparison with preoperative MRIs ( $P = 0.302$  and  $0.809$ , respectively). The average long axis and cortical thickness of intramammary LNs on the postoperative study were  $7$  and  $3.2$  mm, while on the preoperative MRI they were  $6.7$  and  $3.1$  mm respectively.

Overall, enlargement and cortical thickening were seen in  $5/50$  (10%) patients. No LNs demonstrated occurrence of lack of

a fatty hilum, irregularity, heterogeneity, matting, or axillary LN asymmetry. No evidence of recurrence was observed at 2-year follow-up.

#### 4 | DISCUSSION

No significant changes in the imaging features of axillary and intramammary LNs on postoperative MRIs were observed in the vast

majority of patients after breast-conserving surgery and adjuvant radiation therapy in breast cancer patients with negative axilla in their first year after surgery. A new lack of fatty hilum, cortical irregularity, heterogeneity, matting, or axillary LN asymmetry were not seen in any of the 310 LNs evaluated. Enlargement and cortical thickening of LNs were observed in 10% of patients and were not related to malignancy in our series as no signs of recurrence were observed at 2-year follow-up.

Several studies have investigated the features of LN on preoperative MRI that indicate metastatic infiltration.<sup>12-24</sup> Although nodal size, cortical thickening, absent fatty hilum, irregularity, heterogeneity, matting, and asymmetry to the opposite axilla can be used to diagnose nodal metastasis, there is significant overlap between the imaging features of benign and malignant nodes. To this date, there is no consensus on which LN features should be used to characterize malignancy; thus, not rarely, the radiologist faces a diagnostic dilemma when evaluating LNs on MRI.

Cortical thickness is one of the most investigated features used to characterize nodal malignancy on MRI.<sup>4,16,17,20,26</sup> A study conducted by Korteweg et al<sup>16</sup> demonstrated that a 3 mm cut-off point for cortical thickness had a sensitivity of 88% and a specificity of 32%, while another study by Luciani et al<sup>17</sup> used a 4 mm cut-off point and found a sensitivity of 78.6% and a specificity of 62.3%. Size and size/cortical thickness ratio were also investigated to differentiate benign from malignant nodes, but again results demonstrated significant overlap.<sup>20</sup> Another feature frequently investigated is the presence of a fatty hilum on LNs.<sup>18,20</sup> Although the absence of fatty hilum is frequently seen in metastatic LNs, this can also be seen in up to one-third of benign LNs.<sup>16</sup> Baltzer et al<sup>15</sup> demonstrated that cortical irregularity and axillary LN asymmetry had a very high specificity in diagnosing nodal metastasis. However, data indicate that these features are often absent in patients with metastatic nodal disease.<sup>27,28</sup>

Whereas the majority of studies focused on the preoperative setting, there are scarce data on the imaging features of LNs on MRI in the postoperative period. Kim et al investigated the morphology of axillary LNs on ultrasound in the postoperative period.<sup>25</sup> The authors reviewed 1796 studies from 874 asymptomatic patients after mastectomy and found that only 22 suspicious LNs were detected on surveillance ultrasound, six of which represented nodal metastasis on biopsy. In our study, we also showed that the incidence of abnormal LNs after surgery for breast cancer is low and that the majority of suspicious LNs detected in the postoperative period are benign.

In our study, no occurrence of lack of fatty hilum, irregularity, heterogeneity, matting, or axillary LN asymmetry was observed. Increase in long axis and cortical thickness of axillary and intramammary LNs occurred in 10% of cases, which most likely represented benign sequelae of surgery and adjuvant treatment, since no recurrence was detected at 2-year clinical and imaging follow-up. These results indicate that in patients with negative axilla and LN enlargement in the first year after surgery, short-term imaging follow-up may be an adequate alternative to LN biopsy.

Our retrospective study has some limitations. Only one patient had an MRI study within 3 months after surgery; thus, insights into the early postoperative period are limited. We only included patients with clinically negative axilla and breast-conserving surgery; thus, our results should only be considered relevant for this specific population. In addition, our relatively small population can also be seen as one limitation; thus, prospective studies with a larger number of patients are needed to better understand the imaging aspects of LNs on MRI in the postoperative period. Lastly, even though the postoperative MRIs were performed during or after completion of adjuvant treatment, and patients with postoperative nodal enlargement showed no signs of recurrence on 2-year follow-up, there is a slight possibility that some LN enlargements could be attributed to metastatic disease in patients with false negative sentinel LN biopsy.

In conclusion, LN enlargement and cortical thickening may be observed in a few patients in the postoperative period. In patients with clinically negative axilla, these changes in morphology are often related to treatment and favor short-term follow-up as an alternative to LN biopsy.

## ACKNOWLEDGMENTS

This study received funding from the NIH/NCI Cancer Center Support Grant (P30 CA008748) and the Breast Cancer Research Foundation.

## ORCID

Katja Pinker  <https://orcid.org/0000-0002-2722-7331>

## REFERENCES

1. Tuthill LL, Reynolds HE, Goulet RJ. Biopsy of sentinel lymph nodes guided by lymphoscintigraphic mapping in patients with breast cancer. *AJR Am J Roentgenol*. 2001;176:407-411.
2. Dengel LT, Van Zee KJ, King TA, et al. Axillary dissection can be avoided in the majority of clinically node-negative patients undergoing breast-conserving therapy. *Ann Surg Oncol*. 2014;21:22-27.
3. Giuliano AE, Hunt KK, Ballman KV, et al. Axillary dissection vs no axillary dissection in women with invasive breast cancer and sentinel node metastasis: a randomized clinical trial. *JAMA*. 2011;305:569-575.
4. Pilewskie M, Jochelson M, Gooch JC, Patil S, Stempel M, Morrow M. Is preoperative axillary imaging beneficial in identifying clinically node-negative patients requiring axillary lymph node dissection? *J Am Coll Surg*. 2016;222:138-145.
5. Hieken TJ, Trull BC, Boughey JC, et al. Preoperative axillary imaging with percutaneous lymph node biopsy is valuable in the contemporary management of patients with breast cancer. *Surgery*. 2013;154(4):831-840:discussion 38-40.
6. Boland MR, Ni Cearbhaill R, Fitzpatrick K, et al. A positive node on ultrasound-guided fine needle aspiration predicts higher nodal burden than a positive sentinel lymph node biopsy in breast carcinoma. *World J Surg*. 2016;40:2157-2162.
7. Farrell T, Adams NC, Stenson M, et al. The Z0011 trial: is this the end of axillary ultrasound in the pre-operative assessment of breast cancer patients? *Eur Radiol*. 2015;25:2682-2687.

8. Cho N, Han W, Han B-K, et al. Breast cancer screening with mammography plus ultrasonography or magnetic resonance imaging in women 50 years or younger at diagnosis and treated with breast conservation therapy. *JAMA Oncol.* 2017;3:1495-1502.
9. Kim EJ, Kang BJ, Kim SH, Youn IK, Baek JE, Lee HS. Diagnostic performance of and breast tissue changes at early breast MR imaging surveillance in women after breast conservation therapy. *Radiology.* 2017;284:656-666.
10. Weinstock C, Campassi C, Goloubeva O, et al. Breast magnetic resonance imaging (MRI) surveillance in breast cancer survivors. *Springerplus.* 2015;4:459.
11. Ecanow JS, Abe H, Newstead GM, Ecanow DB, Jeske JM. Axillary staging of breast cancer: what the radiologist should know. *Radiographics.* 2013;33:1589-1612.
12. Kvistad KA, Rydland J, Smethurst HB, Lundgren S, Fjosne HE, Haraldseth O. Axillary lymph node metastases in breast cancer: preoperative detection with dynamic contrast-enhanced MRI. *Eur Radiol.* 2000;10:1464-1471.
13. Rautiainen S, Könönen M, Sironen R, et al. Preoperative axillary staging with 3.0-T breast MRI: clinical value of diffusion imaging and apparent diffusion coefficient. *PLoS ONE.* 2015;10:e0122516.
14. Murray AD, Staff RT, Redpath TW, et al. Dynamic contrast enhanced MRI of the axilla in women with breast cancer: comparison with pathology of excised nodes. *Br J Radiol.* 2002;75:220-228.
15. Baltzer P, Dietzel M, Burmeister HP, et al. Application of MR mammography beyond local staging: is there a potential to accurately assess axillary lymph nodes? Evaluation of an extended protocol in an initial prospective study. *AJR Am J Roentgenol.* 2011;196:W641-W647.
16. Korteweg MA, Zwanenburg J, Hoogduin JM, et al. Dissected sentinel lymph nodes of breast cancer patients: characterization with high-spatial-resolution 7-T MR imaging. *Radiology.* 2011;261:127-135.
17. Luciani A, Pigneur F, Ghozali F, et al. Ex vivo MRI of axillary lymph nodes in breast cancer. *Eur J Radiol.* 2009;69:59-66.
18. Mortellaro VE, Marshall J, Singer L, et al. Magnetic resonance imaging for axillary staging in patients with breast cancer. *J Magn Reson Imaging.* 2009;30:309-312.
19. Rahbar H, Conlin JL, Parsian S, et al. Suspicious axillary lymph nodes identified on clinical breast MRI in patients newly diagnosed with breast cancer: can quantitative features improve discrimination of malignant from benign? *Acad Radiol.* 2015;22:430-438.
20. Scaranelo AM, Eiada R, Jacks LM, Kulkarni SR, Crystal P. Accuracy of unenhanced MR imaging in the detection of axillary lymph node metastasis: study of reproducibility and reliability. *Radiology.* 2012;262:425-434.
21. Schipper R-J, Paiman M-L, Beets-Tan R, et al. Diagnostic performance of dedicated axillary T2- and diffusion-weighted MR imaging for nodal staging in breast cancer. *Radiology.* 2015;275:345-355.
22. Hyun SJ, Kim EK, Moon HJ, Yoon JH, Kim MJ. Preoperative axillary lymph node evaluation in breast cancer patients by breast magnetic resonance imaging (MRI): can breast MRI exclude advanced nodal disease? *Eur Radiol.* 2016;26:3865-3873.
23. Fornasa F, Nesoti MV, Bovo C, Bonavina MG. Diffusion-weighted magnetic resonance imaging in the characterization of axillary lymph nodes in patients with breast cancer. *J Magn Reson Imaging.* 2012;36:858-864.
24. Lima M, Kataoka M, Okumura R, Togashi K. Detection of axillary lymph node metastasis with diffusion-weighted MR imaging. *Clin Imaging.* 2014;38:633-636.
25. Kim HJ, Kwak JY, Choi JW, et al. Impact of US surveillance on detection of clinically occult locoregional recurrence after mastectomy for breast cancer. *Ann Surg Oncol.* 2010;17:2670-2676.
26. Abe H, Schacht D, Kulkarni K, et al. Accuracy of axillary lymph node staging in breast cancer patients: an observer-performance study comparison of MRI and ultrasound. *Acad Radiol.* 2013;20:1399-1404.
27. Uematsu T, Sano M, Homma K. In vitro high-resolution helical CT of small axillary lymph nodes in patients with breast cancer: correlation of CT and histology. *AJR Am J Roentgenol.* 2001;176:1069-1074.
28. Britton PD, Goud A, Godward S, et al. Use of ultrasound-guided axillary node core biopsy in staging of early breast cancer. *Eur Radiol.* 2009;19:561-569.

**How to cite this article:** Horvat JV, Morris EA, Bernard-Davila B, et al. MRI evaluation of axillary and intramammary lymph nodes in the postoperative period. *Breast J.* 2019;25:916-921. <https://doi.org/10.1111/tbj.13355>