

UCSF

UC San Francisco Previously Published Works

Title

Preoperative CT-Guided percutaneous wire localization of ground glass pulmonary nodules with a modified Kopans wire.

Permalink

<https://escholarship.org/uc/item/6qr3m26c>

Journal

Journal of thoracic disease, 5(2)

ISSN

2072-1439

Authors

Kohi, Maureen P
Naeger, David M
Kukreja, Jasleen
[et al.](#)

Publication Date

2013-04-01

DOI

10.3978/j.issn.2072-1439.2012.07.05

Peer reviewed

Preoperative CT-Guided percutaneous wire localization of ground glass pulmonary nodules with a modified Kopans wire

Maureen P. Kohi¹, David M. Naeger¹, Jasleen Kukreja², Nicholas Fidelman¹, Jeanne M. LaBerge¹, Roy L. Gordon¹, Robert K. Kerlan Jr¹

¹University of California, San Francisco, Department of Radiology and Biomedical Imaging, 505 Parnassus Ave., M-391, San Francisco, CA 94143-0628, USA; ²University of California, San Francisco Department of Surgery, 505 Parnassus Ave., San Francisco, CA 94122, USA

ABSTRACT

Purpose: To report a technique of using a modified Kopans wire to localize ground glass pulmonary nodules prior to resection.

Methods: CT-guided preoperative localization of ground glass nodules was performed using the modified Kopans wire.

Results: In both cases, the wire successfully localized the ground glass nodule and the surgeon was able to remove the nodule during video-assisted thoracoscopic wedge resection.

Conclusions: Preoperative CT-guided insertion of the modified Kopans wire can result in successful wedge resection of ground glass nodules. The reinforced segment of the modified Kopans wire serves as an excellent source of palpation and localization for the surgeon.

KEY WORDS

CT-guided; modified Kopans wire; ground glass nodules

J Thorac Dis 2013;5(2):E31-E34. doi: 10.3978/j.issn.2072-1439.2012.07.05

Introduction

Preoperative localization of breast lesions with a hookwire has become a standard radiologic practice (1-3). The technique is advantageous because the needle is accurately positioned under image guidance and once deployed, the hook maintains the wire in position until the patient can undergo surgical resection of the suspicious lesion (4). With the advent of video-assisted thoracoscopic surgery (VATS), thoracotomy is no longer required for the excision of peripheral lung nodules. However, VATS is limited to lesions which can be seen or palpated by the surgeon. Failure to visualize or palpate a lesion can lead to conversion thoracotomy rates of up to 46% (5). Preoperative localization of lung nodules which are too small to palpate or too far from the pleural surface to see or palpate during thoracoscopy

was first described by Mack *et al.* (6).

This technique involves placement of a wire in or adjacent to a pulmonary nodule using CT guidance. Currently there are no localizing wires available specifically designed for lung tissue. Previous reports of localization have described the use of the nonmodified Kopans, Hawkins, and other innovative wires in localizing solitary pulmonary nodules (7-9). The majority of cases of wire localization have involved solid pulmonary nodules. We present two cases of preoperative localization of ground glass nodules (GGNs) using a modified Kopans wire. The modified Kopans differs from the nonmodified in that it bears a thick reinforced segment which is designed to be in or adjacent to the lesion. This reinforced segment allows for better palpation and visualization. To our knowledge, this is the first publication describing localization with this form of wire and specifically for GGNs.

Case I

A 46-year-old woman underwent a CT chest for evaluation of chronic cough. The CT demonstrated a 1cm GGN in the central portion of the left lower lobe (Figure 1). This nodule was later biopsied and the final pathology documented atypical cells suspicious for adenocarcinoma *in situ* (formerly known as bronchioalveolar carcinoma). Surgical resection through VATS

Corresponding to: Maureen P. Kohi, MD. Department of Radiology and Biomedical Imaging, 505 Parnassus Ave., M-391 Box 0628 San Francisco, CA 94143-0628, USA. Email: maureen.kohi@ucsf.edu.

Submitted Apr 29, 2012. Accepted for publication Jul 01, 2012.
Available at www.jthoracdis.com

ISSN: 2072-1439

© Pioneer Bioscience Publishing Company. All rights reserved.

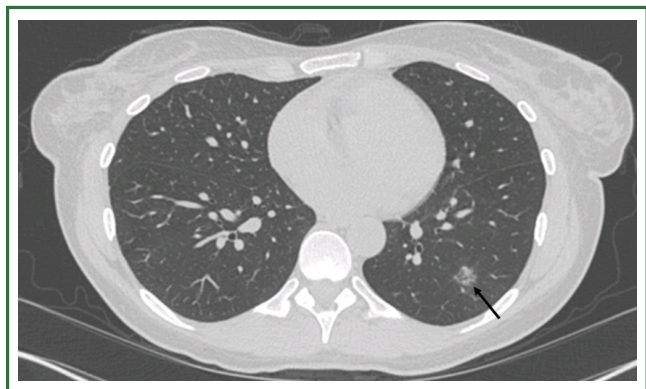

Figure 1. Supine transaxial CT chest image demonstrates 1 cm ground glass nodule in the central portion of the left lower lobe (arrow).

was planned but because of the ground glass nature of the nodule and its distance from the pleural surface, preoperative wire localization was requested.

The wire localization was performed using a helical CT scanner (HiSpeed Advantage; General Electric Medical Systems, Milwaukee, WI). The optimal skin entry was determined following consultation with the referring surgeon. Conscious sedation was performed using a combination of Fentanyl and Versed. Following informed consent, the patient was positioned prone on the CT scanner table. An initial scan with 2.5 mm sections through the area of the suspected nodule was performed so that the entry skin site, depth, and angulation of the needle could be planned. The skin entry site was marked and prepped with chlorhexidine and draped in the usual sterile fashion. The length of the hookwire (Modified Kopans; Cook, Bloomington, IN) was determined by the depth required to reach the lesion from the skin surface plus an additional 1.5 cm in order to position the stiff portion of wire adjacent to or within the nodule. Following local anesthesia of the soft tissues with 1% lidocaine, using serial CT scans to confirm locations, a 20-gauge spinal needle was positioned adjacent to the nodule. Once the tip was placed at the desired location, the stylet was removed and the hookwire was deployed by pulling back the spinal needle; additional CT image confirmed final placement (Figure 2). The portion of wire external to the patient was secured to the patient's skin in a sterile fashion with gauze and tape. The patient was then transferred to the operating room for wedge resection. A small pneumothorax was present at the completion of the procedure. The patient underwent successful wedge resection of the nodule and the localizing hookwire. Final pathology of the nodule confirmed adenocarcinoma *in situ*.

Case 2

A 71-year-old male who underwent a CT abdomen and pelvis in



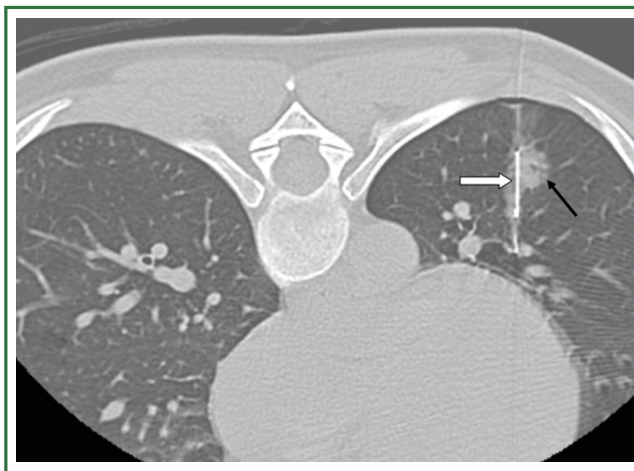

Figure 2. Prone transaxial CT chest image after placement demonstrates the hookwire (white arrow) adjacent to the ground glass nodule (black arrow). Note the positioning of the reinforced portion of the wire is adjacent to the ground glass opacification.

June 2010 for work up of additional treatments for his Crohn's disease, was found to have a 1.5 cm GGN in the right lower lobe (Figure 3). He had a 6-month follow up PET/CT which demonstrated slight interval increase in size of the nodule without discernable hypermetabolism beyond background. The patient reported no respiratory symptoms. This nodule was suspicious for adenocarcinoma *in situ* based on its imaging characteristics and surgical resection was planned. Due to the ground glass nature of the nodule, preoperative wire localization was requested.

The procedure was performed with a similar technique to case 1. Following local anesthesia of the soft tissues with 1% lidocaine, using serial CT images for guidance, a 20-gauge spinal needle was advanced into the nodule. Once the tip was placed at the desired location, the stylet was removed and the hookwire was deployed by pulling back the Chiba needle; additional CT images confirmed placement (Figure 4). The portion of the wire external to the patient was secured to the patient's skin in a sterile fashion with gauze and tape. The patient was then transferred to the operating room for wedge resection. A small pneumothorax was present at the completion of the procedure. The patient underwent successful wedge resection of the nodule and the localizing hookwire. Final pathology of the nodule was adenocarcinoma *in situ*.

Discussion

VATS is a minimally invasive surgical solution for resection of solitary pulmonary nodules. However, VATS-assisted wedge resection can be challenging in cases where the nodule is too small or too far from the pleural surface, or lacks sufficient



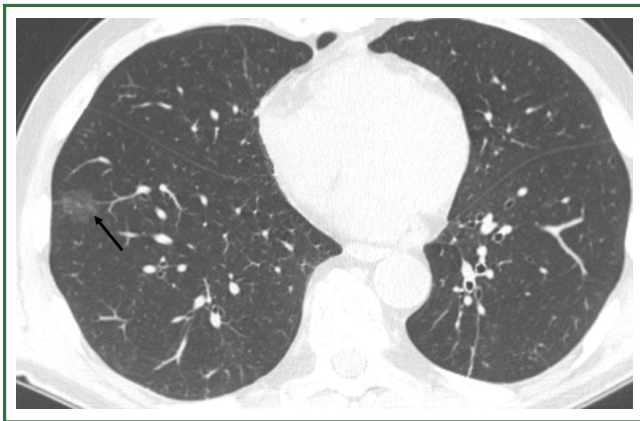

Figure 3. Supine transaxial CT chest image demonstrates 1.5 cm ground glass nodule in the peripheral right lower lobe (arrow).

density such as GGNs to be palpable by the surgeon.

Several preoperative and intraoperative nodule localization techniques have been reported in the literature. CT-guided methylene blue or colored collagen injection has been described though is limited by the rapid spread of the dye through the lung parenchyma (10,11).

Intraoperative tattooing of lung lesions has also been described, though this technique requires palpation of the lesion, much like resection without pre-operative localization (12). Intraoperative endoscopic ultrasound has also been used to identify peripheral nodules, but with a high false negative rate up to 40% (13).

Hookwire needle localization of pulmonary nodules was first described by Mack *et al.* (6), using the principles and techniques used for years to locate breast lesions prior to surgery. Several reports have described modifications to this technique. Plunkett *et al.* (14) described the use of the Hawkins III breast lesion localization system (Angiotech Pharmaceuticals Inc; Vancouver, BC, Canada), though wire dislodgement occurred in 2 of 20 patients. Surgical time was prolonged in these two cases, but without having to convert to open thoracotomy.

Shah *et al.* (7) used the nonmodified Kopans wire to localize seventeen nodules in fourteen patients. Only 1 case of wire dislodgement was reported; local pulmonary hemorrhage was detected on post-localization CT in six patients. All nodules were successfully resected. Shepard *et al.* (15) also used the nonmodified Kopans wire; dislodgement occurred in 2 of 10 patients and small pneumothoraces occurred in three patients. Successful nodule resection was performed in all ten patients through VATS.

There is no commercially available hookwire specifically designed for localizing lung nodules. Additionally, there is no consensus with regards to which wire to use for cases of GGNs. We favor the use of the modified Kopans wires; the reinforced segment of the wire allows for an additional tool in visualizing

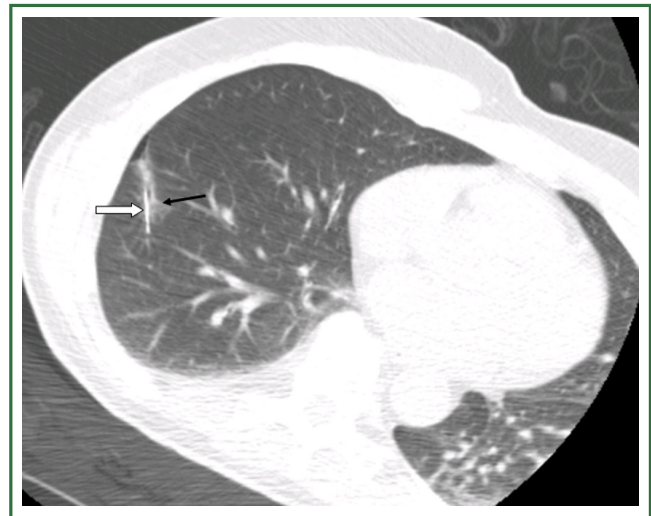

Figure 4. Left lateral decubitus transaxial CT chest image demonstrates placement of the hookwire (white arrow) adjacent to the ground glass nodule (black arrow). Note the precise positioning of the stiff portion of the wire adjacent to the ground glass opacification.

or palpating the nodule. We prefer to deploy the wire through either a spinal needle which bears a stylet. The stylet protects against introduction of air into the pleural space. Once in proper position, the stylet can be quickly removed and the hookwire can be deployed.

Previous reports describe wire localization of solid pulmonary nodules, with only a few reported cases of GGNs. We believe GGN may be localized with the same ease, and indeed may become a more common indication for localization given GGNs often lack the density to be easily palpated.

Both our patients experienced a small pneumothorax following wire deployment. This did not affect the patient's status, and were ultimately inconsequential as the patients went immediately to the operating room to undergo VATS. According to the literature asymptomatic pneumothorax may occur in 30% of the patients (16). Additional complications include parenchymal hemorrhages which rarely affect the outcome of the procedure, and potential wire dislodgement following placement. The latter is of particular concern because if the procedure is not salvaged through wide excision, conversion to open thoracotomy may be required.

In both of our cases, the wires successfully localized the lesion for the surgeon and were removed in the operating room. This may be due to the use of the modified Kopans wire, which has a sturdier portion proximal to the hook. In addition, the distance between the hookwire tip and the pleura was always greater than 3 cm, a factor demonstrated to correlate with successful wire localization (16).

In summary, we have described preoperative wire localization

of GGNs with a modified Kopans wire resulting in successful surgical resection. The modified Kopans wire, secondary to its reinforced segment is an excellent and effective tool in facilitating thoracoscopic surgery for wedge resection of pulmonary nodules that are too small, too far from the pleural surface, or not dense enough to see or palpate. However, further research is required to determine the optimal pulmonary nodule pre-resection localization technique.

Acknowledgements

Disclosure: The authors declare no conflict of interest.

References

1. Finch IJ. Preoperative CT-guided percutaneous localization of small masses with a Kopans needle. *AJR Am J Roentgenol* 1991;157:179-80.
2. Kopans DB, DeLuca S. A modified needle-hookwire technique to simplify preoperative localization of occult breast lesions. *Radiology* 1980;134:781.
3. Meyer JE, Kopans DB. Preoperative roentgenographically guided percutaneous localization of occult breast lesions: three-year experience with 180 patients and description of a method. *Arch Surg* 1982;117:65-8.
4. Morrison WB, Sanders TG, Parsons TW, et al. Preoperative CT-guided hookwire needle localization of musculoskeletal lesions. *AJR Am J Roentgenol* 2001;176:1531-3.
5. Pittet O, Christodoulou M, Pezzetta E, et al. Video-assisted thoracoscopic resection of a small pulmonary nodule after computed tomography-guided localization with a hook-wire system. Experience in 45 consecutive patients. *World J Surg* 2007;31:575-8.
6. Mack MJ, Gordon MJ, Postma TW, et al. Percutaneous localization of pulmonary nodules for thoracoscopic lung resection. *Ann Thorac Surg* 1992;53:1123-4.
7. Shah RM, Spirn PW, Salazar AM, et al. Localization of peripheral pulmonary nodules for thoracoscopic excision: value of CT-guided wire placement. *AJR Am J Roentgenol* 1993;161:279-83.
8. Kanazawa S, Ando A, Yasui K, et al. Localization of pulmonary nodules for thoracoscopic resection: experience with a system using a short hookwire and suture. *AJR Am J Roentgenol* 1998;170:332-4.
9. Sawhney R, McCowin MJ, Wall SD, et al. Fluoroscopically guided placement of the Kopans hookwire for lung nodule localization prior to thoracoscopic wedge resection. *J Vasc Interv Radiol* 1999;10:1133-4.
10. Asamura H, Kondo H, Naruke T, et al. Computed tomography-guided coil injection and thoracoscopic pulmonary resection under roentgenographic fluoroscopy. *Ann Thorac Surg* 1994;58:1542-4.
11. Wicky S, Mayor B, Cuttat JF, et al. CT-guided localizations of pulmonary nodules with methylene blue injections for thoracoscopic resections. *Chest* 1994;106:1326-8.
12. Willekes L, Boutros C, Goldfarb MA. VATS intraoperative tattooing to facilitate solitary pulmonary nodule resection. *J Cardiothorac Surg* 2008;3:13.
13. Shennib H, Bret P. Intraoperative transthoracic ultrasonographic localization of occult lung lesions. *Ann Thorac Surg* 1993;55:767-9.
14. Plunkett MB, Peterson MS, Landreneau RJ, et al. Peripheral pulmonary nodules: preoperative percutaneous needle localization with CT guidance. *Radiology* 1992;185:274-6.
15. Shepard JA, Mathisen DJ, Muse VV, et al. Needle localization of peripheral lung nodules for video-assisted thoracoscopic surgery. *Chest* 1994;105:1559-63.
16. Seo JM, Lee HY, Kim HK, et al. Factors determining successful computed tomography-guided localization of lung nodules. *J Thorac Cardiovasc Surg* 2012;143:809-14.



Cite this article as: Kohi MP, Naeger DM, Kukreja J, Fidelman N, LaBerge JM, Gordon RL, Kerlan RK Jr. Preoperative CT-Guided percutaneous wire localization of ground glass pulmonary nodules with a modified kopans wire. *J Thorac Dis* 2013;5(2):E31-E34. doi: 10.3978/j.issn.2072-1439.2012.07.05