

# UCSF

## UC San Francisco Previously Published Works

### Title

Influenza-associated global amnesia and hippocampal imaging abnormality

### Permalink

<https://escholarship.org/uc/item/6690q87w>

### Journal

Neurocase, 20(4)

### ISSN

1355-4794

### Authors

Lopez, Jonathan  
Lomen-Hoerth, Catherine  
Deutsch, Gayle K  
et al.

### Publication Date

2014-07-04

### DOI

10.1080/13554794.2013.791864

Peer reviewed



Published in final edited form as:

*Neurocase*. 2014 August ; 20(4): 446–451. doi:10.1080/13554794.2013.791864.

## Influenza-associated global amnesia and hippocampal imaging abnormality

Jonathan Lopez, MD<sup>1</sup>, Catherine Lomen-Hoerth, MD, PhD<sup>2</sup>, Gayle K. Deutsch, PhD<sup>1,3</sup>, Geoffrey A. Kerchner, MD, PhD<sup>1,3</sup>, and Anita Koshy, MD<sup>1,4,\*</sup>

<sup>1</sup>Department of Neurology and Neurological Sciences, Stanford University School of Medicine, Stanford, CA, USA

<sup>2</sup>Department of Neurology, University of California, San Francisco, San Francisco, CA, USA

<sup>3</sup>Stanford Center for Memory Disorders, Stanford University School of Medicine, Stanford, CA, USA

<sup>4</sup>Department of Medicine (Division of Infectious Diseases), Stanford University School of Medicine, Stanford, CA, USA

### Abstract

The acute phase of influenza infection is rarely associated with significant cognitive dysfunction. We describe a case of a 24 year-old man who developed global amnesia in the acute phase of influenza A infection. His deficits resolved over the course of several weeks. Transient abnormalities of diffusion and T2-weighted imaging were seen in the bilateral hippocampi. We review cerebral complications of influenza and discuss the possible role of previously proposed mechanisms in our patient's case.

### Introduction

Influenza A infection typically manifests as a self-limited respiratory and constitutional syndrome without nervous system involvement; however, it is occasionally associated with cerebral manifestations ranging from mild cognitive effects to encephalopathy, parkinsonism, and seizure (Henry, 2010). Here we report a case of a patient who developed an amnesic syndrome associated with T2 abnormalities in the bilateral hippocampi during the acute phase of influenza A infection.

### Patient Report

A 24 year-old previously healthy right-handed software engineer developed fever, chills, malaise, diffuse arthralgias and myalgias. The following day, his girlfriend and his sister reported that he was unable to recall concurrent events or events from the past six months. He recognized them, but he did not remember that his sister had recently moved from overseas to San Francisco (where he lives). Despite their attempts to explain, he repeatedly asked where he was, how he got there, and why his sister was there. They brought him to the emergency room for evaluation three days after onset of fever because he was not improving.

**Correspondence:** Address correspondence to Dr. Lopez, Stanford University Medical Center, Department of Neurology, 750 Welch Road, Suite 317, Palo Alto, CA 94304-1510, phone (650) 721-5889, fax (650) 723-7299, and jonlopez@stanford.edu..

\*Present address: Department of Neurology, University of Arizona, College of Medicine

Upon arrival at the emergency room, he was found to be afebrile and with normal vital signs. His general exam was unremarkable. He was not agitated, and denied delusions, hallucinations, or significant mood changes. On a brief cognitive test, he was unable to recall any of the three cue words given after a delay of three minutes. The remainder of his neurologic examination was normal. His family confirmed that he had no significant past medical history. There was no known personal or familial history of migraine, seizure, or stroke, and no recent history of head trauma, emotional distress, or strenuous physical activity. He had not developed any febrile illness for the past year and had not travelled out of the country in over six months. He graduated from a four-year college and, at the time of presentation, was employed as a software engineer. Family history included late-onset dementia in his paternal grandfather. Comprehensive laboratory evaluation revealed only a nasal swab positive for Influenza A (Table 1). Non-contrast computed tomography (CT) of the head and a chest radiograph were normal. He was discharged from the emergency room with close outpatient follow up.

Seven days after symptom onset, the patient was seen in follow-up. At that time, according to the patient and his family, his constitutional symptoms had resolved. His memory was improving but was not at baseline. His Montreal Cognitive Assessment (MoCA) score was 25/30, missing three points for delayed recall of five memory words, one point for numbering on a clock face, and two points for abstraction. On the same day, 1.5-Tesla (1.5T) magnetic resonance imaging (MRI) of the brain revealed FLAIR hyperintensity and restricted diffusion throughout the bilateral hippocampi, without involvement of other brain areas (Figure 1A-C). Ten days after symptom onset, the patient had a normal electroencephalogram.

Twenty-one days after symptom onset, the patient and his family stated that his memory was still improving but had not yet returned to baseline. To clarify the range and severity of cognitive deficits, beyond what may be achieved with the MoCA, we performed a comprehensive neuropsychological evaluation and found significant, isolated deficits of verbal delayed episodic memory function (Table 2). On the same day, dedicated ultra-high field 7-Tesla (7T) MRI of the hippocampus (Kerchner *et al.*, 2012), available as part of a research protocol, revealed no abnormal T2-weighted signal or other abnormality (Figure 1D), consistent with interval improvement from the prior study. Shortly thereafter, he returned to full-time work.

Fifty-six days after symptom onset, the patient had his final clinical evaluation. His episodic memory dysfunction had resolved (Table 2). There were interval improvements in other cognitive domains, although he was not deficient in those domains at baseline, suggesting that practice effects may have played a role in these improvements. He was discharged from clinic with a final diagnosis of influenza-associated prolonged global amnesia

## Discussion

Our patient developed an amnesic syndrome in the acute phase of influenza A infection. Episodic memory failure was evident at initial presentation and on subsequent neuropsychological tests (Table 2). Imaging revealed evidence of cytotoxic edema diffusely affecting only the bilateral hippocampi. Three weeks after symptom onset high resolution 7T MRI of the hippocampus revealed normal hippocampal morphology without evidence of residual injury (Fig. 1); although the follow-up imaging was done on a different scanner than the initial evaluation, 7T MRI would be expected to be even more sensitive than 1.5T at elucidating subtle T2 signal abnormalities in the hippocampus. Several weeks later, the psychometric abnormality had resolved (Table 2). Together, both neuropsychological and imaging data point to a transient syndrome of hippocampal dysfunction.

Cerebral dysfunction associated with influenza infection has primarily been described in relation to the major influenza pandemics of the past two centuries. Post-infectious complications are most commonly reported. Among the most notable, Encephalitis Lethargica (EL) is a clinical syndrome marked by symptoms of high fever, oculomotor dysfunction, confusion, somnolence or insomnia, hyperkinetic movement disorders, and in many cases, death due to respiratory failure. Postencephalitic Parkinsonism (PEP) and oculogyric crisis have been described in the subacute phase of EL. Influenza is suspected to play a role in the pathophysiology of at least some cases of EL and PEP, although the association remains controversial (Dickman, 2001). Other post-infectious complications include encephalitis and encephalomyelitis, as well as a wide range of transient symptoms not associated with an inflammatory profile on CSF or imaging (Henry, 2010). Neurological symptoms during acute infection are rare. Influenza-associated acute encephalopathy (IAE) is a recently recognized syndrome that was initially reported among Japanese and Taiwanese children, but has subsequently been described in children and adults from diverse ethnic backgrounds. Symptoms include high fever, lethargy, aphasia, convulsions, and headache. Unlike Reye's syndrome, it is not associated with use of salicylates or hepatic steatosis. The initial neurologic symptoms of IAE typically coincide with respiratory symptoms, and complete recovery usually occurs over weeks to months. CSF pleocytosis is unusual, although influenza RNA may be detected in the CSF by PCR (Wang, Li, & Li, 2010; Davis, 2010; Fujimoto *et al.*, 1998). Imaging is typically unremarkable, although diffuse hemispheric edema with restricted diffusion, thalamic necrosis, brainstem and cerebellar lesions, and cerebral vasculopathy have been described in acute necrotizing encephalopathy (ANE), a severe variant with a high degree of mortality (Akins *et al.*, 2010).

In our patient, imaging and neuropsychological testing point to predominant hippocampal involvement. Although it is difficult to draw definitive conclusions about the mechanism of our patient's hippocampal injury with the available data, we suspect that he developed an aberrant parainfectious response to influenza A similar to one proposed mechanism of IAE/ANE (Wang *et al.*, 2010). Consistent with this suspicion, a recent study in mice infected by intranasal inoculation with a non-neurotropic influenza strain displayed specific memory deficits, elevation of hippocampal cytokines produced by activated microglia, and changes in hippocampal neuronal morphology without detection of viral RNA in the hippocampi during the acute phase of infection (Jurgens, Amancherla, & Johnson, 2012).

For several reasons, we think that our patient's presentation is unlikely to be due to direct viral invasion by influenza. Rapid resolution of T2-weighted MRI abnormalities is inconsistent with the imaging pattern seen in most neuroinvasive viral infections (Osborn, 1994). Highly pathogenic strains of influenza, such as H5N1 (avian flu), may cross the blood-brain barrier during infection and cause neurologic injury; however, the pattern generally follows a typical progression, with widespread inflammation and injury of other CNS structures prior to hippocampal involvement (Gao *et al.*, 2010; Jang *et al.*, 2009). Humans rarely contract avian flu in North America (Centers for Disease Control and Prevention [CDC], 2012). Finally, the strains most commonly isolated during the US 2011-2012 influenza season (H1 and H3) are not known to cross the blood-brain barrier (Davis, 2010; CDC, 2012). Other less likely etiologies for this presentation include co-infection with or reactivation of a latent virus with hippocampal tropism (such as HSV-1, HHV-6, or HHV-7) (Ball, 2003; Sugaya *et al.*, 2002), prolonged postictal amnesia (Maheu, Adam, Hazemann, Baulac, & Samson, 2004), persistent seizure activity limited to the mesial temporal lobes (Lee *et al.*, 1992), or a separate and undetected toxic or metabolic disorder (Forster *et al.*, 2012).

Our report of a patient with rapid-onset prolonged amnesic syndrome and transient hippocampal imaging abnormalities expands the clinical spectrum of neurologic

manifestations during the acute phase of influenza infection. Influenza should be considered when evaluating a patient with a focal or global cognitive deficit associated with a febrile illness.

## Acknowledgments

This research was supported by funds from the National Institute of Health NS065116 (AAK).

## References

- Henry J, Smeyne RJ, Jang H, Miller B, Okun MS. Parkinsonism and neurological manifestations of influenza throughout the 20th and 21st centuries. *Parkinsonism & Related Disorders*. 2010; 16:566–571. [PubMed: 20650672]
- Kerchner GA, Deutsch GK, Zeineh M, Dougherty RF, Saranathan M, Rutt BK. Hippocampal CA1 apical neuropil atrophy and memory performance in Alzheimer's disease. *NeuroImage*. 2012; 63:194–202. [PubMed: 22766164]
- Dickman MS. Von Economo encephalitis. *Archives of Neurology*. 2001; 58:1696–1698.
- Wang GF, Li W, Li K. Acute encephalopathy and encephalitis caused by influenza virus infection. *Current Opinion in Neurology*. 2010; 23:305–311. [PubMed: 20455276]
- Davis L. Neurologic and Muscular Complications of the 2009 Influenza A (H1N1) Pandemic. *Current Neurology and Neuroscience Reports*. 2010; 10:476–483. [PubMed: 20697982]
- Fujimoto S, Kobayashi M, Uemura O, Mitsuji I, Tsunesaburo A, Toshiyuki K, Yoshiro W. PCR on cerebrospinal fluid to show influenza-associated acute encephalopathy or encephalitis. *Lancet*. 1998; 352:873–875. [PubMed: 9742980]
- Akins PT, Belko J, Uyeki TM, Axelrod Y, Lee KK, Silverthorn J. H1N1 encephalitis with malignant edema and review of neurologic complications from influenza. *Neurocritical Care*. 2010; 13:396–406. [PubMed: 20811962]
- Jurgens HA, Amancherla K, Johnson RW. Influenza infection induces neuroinflammation, alters hippocampal neuron morphology, and impairs cognition in adult mice. *Journal of Neuroscience*. 2012; 32:2958–2968.
- Osborn, A. *Diagnostic Neuroradiology*. Mosby; Maryland Heights, MO: 1994.
- Gao R, Dong L, Dong J, Wen L, Zhang Y, Yu H, Shu Y. A systematic molecular pathology study of a laboratory confirmed H5N1 human case. *PLoS ONE*. 2010; 5:e13315. doi:10.1371/journal.pone.0013315. [PubMed: 20976271]
- Jang H, Boltz D, Sturm-Ramirez K, Sturm-Ramirez K, Shepherd KR, Jiao Y, Webster C, Smeyne RJ. Highly pathogenic H5N1 influenza virus can enter the central nervous system and induce neuroinflammation and neurodegeneration. *Proceedings of the National Academy of Sciences of the United States of America*. 2009; 106:14063–14068. [PubMed: 19667183]
- Centers for Disease Control and Prevention. Avian Influenza Current Situation. Jun 21. 2012 Retrieved from: <http://www.cdc.gov/flu/avianflu/avian-flu-summary.htm>
- Centers for Disease Control and Prevention. 2011-2012 Influenza Season Week 37 ending September 15, 2012. Sep 21. 2012 Retrieved from: <http://www.cdc.gov/flu/weekly/weeklyarchives2011-2012/weekly37.htm>
- Ball MJ. Unexplained sudden amnesia, postencephalitic parkinson disease, subacute sclerosing panencephalitis, and alzheimer disease: Does viral synergy produce neurofibrillary tangles? *Archives of Neurology*. 2003; 60:641–642. [PubMed: 12707087]
- Sugaya N, Yoshikawa T, Miura M, Ishizuka T, Kawakami C, Asano Y. Influenza encephalopathy associated with infection with human herpesvirus 6 and/or human herpesvirus 7. *Clinical Infectious Diseases*. 2002; 34:461–466. [PubMed: 11797172]
- Maheu G, Adam C, Hazemann P, Baulac M, Samson S. A case of postictal transient anterograde and retrograde amnesia. *Epilepsia*. 2004; 45:1459–1460. [PubMed: 15509248]
- Lee BI, Lee BC, Hwang YM, Sohn YH, Jung JW, Park SC, Han MH. Prolonged ictal amnesia with transient focal abnormalities on magnetic resonance imaging. *Epilepsia*. 1992; 33:1042–1046. [PubMed: 1464261]

18. Forster A, Griebel M, Gass A, Kern R, Hennerici MG, Szabo K. Diffusion-weighted imaging for the differential diagnosis of disorders affecting the hippocampus. *Cerebrovasc Dis.* 2012; 33:104–115. [PubMed: 22179485]

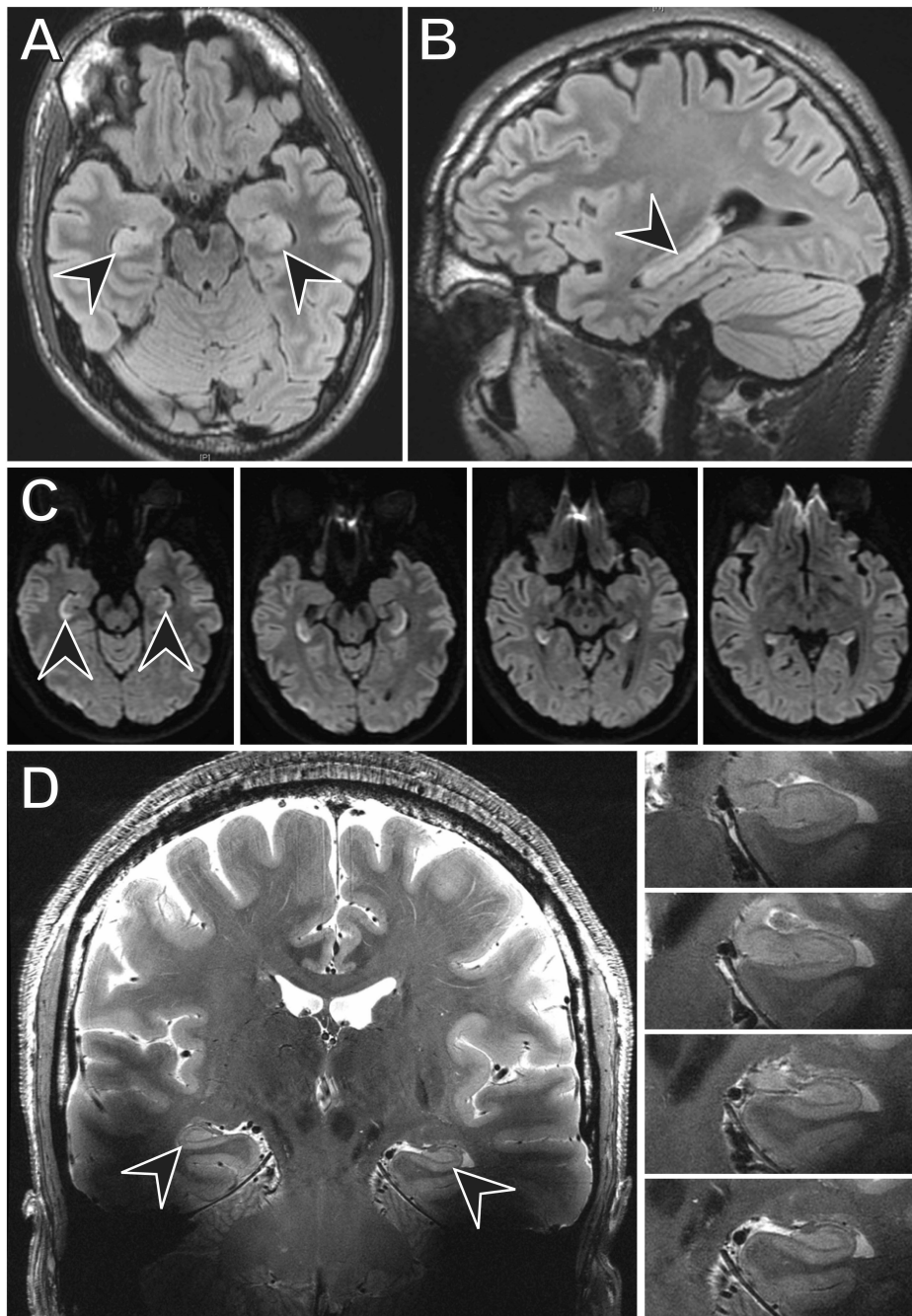

Figure 1.

**Table 1**

## Laboratory evaluations

Day*	Site	Test	Findings	
3	Nasal swab	Influenza A antigen DFA	Positive	
	CSF	Protein	18 mg/dL	Negative/Normal
		Glucose	65 mg/dL	
		WBC	1/mm <sup>3</sup>	
		RBC	1/mm <sup>3</sup>	
		Gram stain		
		Culture		
		HSV PCR		
		Serum	Comprehensive Metabolic Panel	
	Complete blood count			
	Urine	Toxicology		
		Urinalysis		
7	Serum	RPR	Negative/Normal	
		HIV antibody screen		
		TSH		
		B12		
		ANA		

Abbreviations: DFA, direct fluorescent antibody

\* Days after onset of fever



**Table 2**

## Neuropsychological Testing

Test Description	Day 21	Day 56
<i>General Intelligence</i>		
WASI Full-4 IQ*	66	
WASI Verbal IQ*	50	
WASI Performance IQ*	73	
<i>Working Memory and Learning</i>		
WMS-III Digit Span*	99	99
WMS-III Spatial Span*	98	98
HVLT-R Immediate Recall*	55	63
WMS-III Logical Memory I*	16	37
BVMT-R Immediate Recall*	18	50
<i>Delayed Episodic Memory</i>		
HVLT-R Delayed Recall*	< 1***	63
WMS-III Logical Memory II*	< 1***	16
BVMT-R Delayed Recall*	84	84
<i>Executive Function</i>		
Trail Making Test		
Part A**	24	86
Part B**	50	98
Victoria Stroop Test, Interference*	75	98
Letter Fluency**	39	19

Abbreviations: WASI, Wechsler Abbreviated Scale of Intelligence; HVLT-R, Hopkins Verbal Learning Test–Revised; WMS-III, Wechsler Memory Scale, 3rd Edition; BVMT-R, Brief Visuospatial Memory Test–Revised

\* Test scores expressed as age-adjusted percentiles

\*\* Test scores expressed as age- and education-adjusted percentiles

\*\*\* Impairment, defined as 2 standard deviations below average