

UCLA

Proceedings of UCLA Health

Title

Diagnostic Considerations in the Evaluation of Cavitory Lung Lesions

Permalink

<https://escholarship.org/uc/item/61s0r62s>

Journal

Proceedings of UCLA Health, 28(1)

Authors

Tai, Jody

McCullough, Matthew

Publication Date

2024-04-04

CLINICAL VIGNETTE

Diagnostic Considerations in the Evaluation of Cavitory Lung Lesions

Jody Tai, MD and Matthew McCullough, MD

Introduction

Cavitory lung lesions are a nonspecific finding in many disease processes including acute and chronic infections, malignancy, and autoimmune diseases. Location and morphology of a cavitory lesion in addition to history-taking remains crucial in elucidating etiology and guiding evaluation. Our patient presented with acute decompensated heart failure. His clinical picture was complicated by the discovery of cavitory lung lesions with risk factors for both malignant and infectious etiologies.

Case Report

A 54-year-old unhoused male with substance use disorder, and intermittent incarceration presented with one week of chest pain and dyspnea on exertion prior to admission. He was recently admitted to an outside hospital for a similar presentation and was diagnosed with pulmonary embolism and heart failure. He had moderate clot burden and ejection fraction of 20-25%. Imaging noted cavitory pulmonary lesions and mediastinal lymphadenopathy. Endobronchial ultrasound (EBUS) and biopsy raised concern for lymphoproliferative neoplasm of B-cell origin; lymphoplasmacytic lymphoma versus marginal zone lymphoma.

The patient was unaware of these findings and presented to our facility with paroxysmal nocturnal dyspnea, three-pillow orthopnea, dry cough, and worsening bilateral lower extremity swelling. He denied fever, chills, night sweats or unintentional weight loss. He also reported that he had not been taking his furosemide or apixaban since discharge after his medications were stolen. Social history includes 20-pack year of cigarette use, and occasional smoking methamphetamine. He denied intravenous drug use or alcohol use disorder. There was no known tuberculosis exposures, however, he was incarcerated intermittently with and unstable housing. He denied recent travel or sick contacts.

Upon presentation to the emergency room, he was afebrile with blood pressure 125/88, heart rate 120/min, and respiratory rate of 24, he required two liters of oxygen supplementation to maintain oxygen saturation of 99%. Physical exam was notable for diffuse fine rhonchi in bilateral lung fields with diminished breath sounds on the left, and lower extremity +1 pitting edema bilaterally. Bedside point of care ultrasound (POCUS) demonstrated an IVC of 2.4cm. Labs included elevated BNP of 3023 and an anion gap of 5.8. EKG demonstrated a left anterior

fascicular block. CT angiography showed pulmonary embolism. There was a loculated left pleural effusion with patchy foci of ground-glass attenuation within the right lower lobe consolidation and numerous cavitory nodules with air-fluid levels, peribronchial thickening, and mediastinal lymphadenopathy (Figure 1). Further focused imaging with CT chest showed a 2.6-cm cavitory lesion in the right lower lobe, tree-in-bud nodularity of the bilateral lower lobe opacities, and a hydropneumothorax with possible empyema in the loculated left pleural effusion (Figure 2).

The patient was admitted for acute decompensated heart failure and evaluation of pulmonary cavitory nodules. Transthoracic echocardiogram showed ejection fraction of 25-30% with grade III diastolic dysfunction and he was restarted on diuretics. He underwent extensive infectious testing for pulmonary nodules including coccidioides, cryptococcus, aspergillus, histoplasma and pulmonary tuberculosis which all resulted negative. Thoracentesis and thoracotomy showed exudative pleural fluid. However, the pleural fluid was negative for bacterial, aerobic, anaerobic, fungal cultures, MTB and ADA, and BioFire testing. Cytology did not reveal any malignancy. He underwent a mediastinoscopy with excision of two right paratracheal lymph node. Pathology from both lymph nodes was negative for malignancy with sinus histiocytosis and no immunophenotypically abnormal populations on flow cytometry. The patient was discharged on guideline-directed medical therapy for heart failure. He is also followed closely with oncology and pulmonology. A future repeat EBUS is planned with additional biopsies.

Discussion

A cavity is defined as a “gas-filled space, seen as a lucency or low-attenuation area, within pulmonary consolidation, mass, or nodule”¹. This differentiates it from other radiographic findings such as pneumatoceles, cysts, bronchiectasis, or bullae. The differential diagnoses of cavitory lung lesions includes three main etiologies: infectious, malignant, and rheumatologic. Clinical and epidemiological cues help differentiate between the three categories.

The pathophysiology of cavitory formation in the lungs includes necrosis and subsequent expulsion via the bronchial tree². Necrosis can be suppurative or caseous from infection, ischemic from emboli, or from dilatation and subsequent dis-

placement of lung structures. Some pathogenic processes have a higher tendency to cavitate, such as *Mycobacterium tuberculosis* due to its propensity to cause caseous necrosis, or *Klebsiella pneumoniae* with extensive pyogenic lung necrosis associated with toxin release³. The pathophysiology of malignant cavitory formation includes internal tumor cyst formation or internal desquamation of tumor cells with subsequent liquefaction due to treatment-related necrosis⁴.

Primary malignancies causing cavitory lesions are usually of lung parenchymal origin but also be seen in lymphoma and Kaposi's sarcoma in HIV patients. Metastatic cavitory lesions are also possible with squamous cell origin tumor more likely to cavitate. This has been proposed to be related to the pathogenesis of internal desquamation³. If presenting in isolation, wall thickness can be useful for differentiating between benign and malignant processes: a thickness less than 7mm is highly specific for benign disease, and greater than 24mm is highly specific for malignant disease⁵. However, there are some reports of thin-walled carcinomas.

Infectious causes are another broad etiologic category of cavitory lung lesions. Most notable is *Mycobacterium tuberculosis*, well-known for causing cavitory lesions in up to 87% of patients with pulmonary TB. This is likely due to a complex interplay of host matrix metalloproteases, vascular permeability based on proximity to an airway, and the expression of a necrotizing toxin which induces host-cell necrosis⁶. MTB can also mimic malignancy with peritoneal implants and diffuse lymphadenopathy. Other bacterial causes of nodules and cavities include *Nocardia* and *Klebsiella*. Septic emboli can result from hematogenous dissemination of extrapulmonary infections such as endocarditis. These emboli are usually peripherally located in the lung parenchyma².

Although the rheumatologic etiologies for cavitory lesions are not as broad, they are important to rule out. These include lymphocytic interstitial pneumonia, which can be associated with various autoimmune disorders such as rheumatoid arthritis, myasthenia gravis, and Sjogren's syndrome in addition to viral causes such as HIV, Epstein-Barr, and human T-cell leukemia virus⁷. Granulomatosis with polyangiitis, a systemic vasculitis, frequently has pulmonary manifestations with nodules and infiltrates with up to 50% prevalence. These tend to present with upper respiratory tract symptoms³. Notably, the lung nodules of sarcoidosis can also occasionally cavitate, reported in up to 6.8% of patients in one study. They tend to be accompanied by other CT findings including fibrosis, pleural thickening, and ground-glass opacities³.

Conclusion

Cavitory pulmonary lesions are nonspecific findings and can represent sequelae of infection, malignancy, autoimmune processes, or a combination. A broad infectious evaluation should include comprehensive history and evaluation for both fungal and bacterial etiologies. In order to rule out malignancy, the type and location of biopsy is important, for adequate tissue

sampling and to minimize the number of invasive procedures needed. Treatment is primarily medical with therapy targeted at the underlying pathologic process. Some cases require surgical resection.

Figures

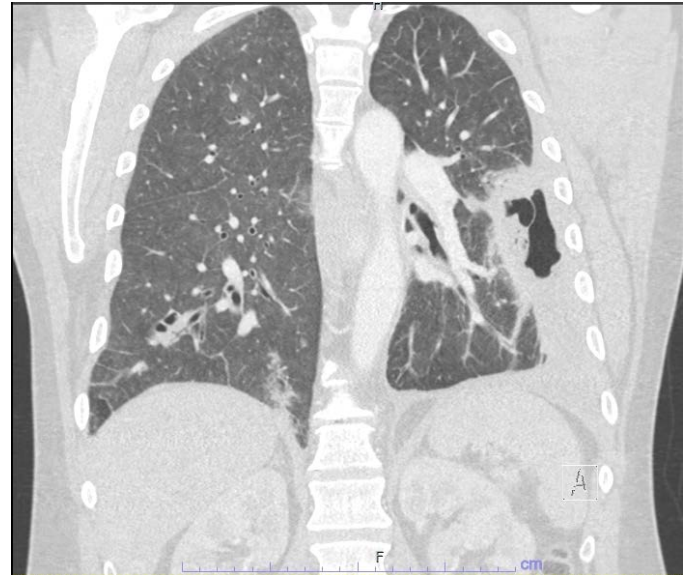

Figure 1. CTPA with right lower lobe consolidation with loculated left pleural effusion.

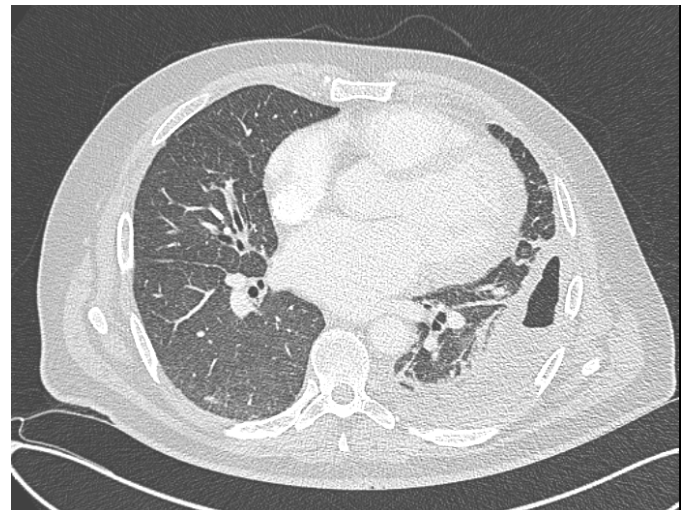

Figure 2. CT chest demonstrating tree-in-bud nodularity of the bilateral lower lobe opacities, and a hydropneumothorax with possible emphysema in the loculated left pleural effusion.

REFERENCES

1. **Parkar AP, Kandiah P.** Differential Diagnosis of Cavitory Lung Lesions. *J Belg Soc Radiol.* 2016 Nov 19; 100(1):100. doi: 10.5334/jbr-btr.1202. PMID: 30151493; PMCID: PMC6100641.
2. **Duong TB, Ceglar S, Reaume M, Lee C.** Imaging Approach to Cavitory Lung Disease. *Ann Am Thorac Soc.*

2020 Mar;17(3):367-371. doi: 10.1513/AnnalsATS.201909-727CC. PMID: 32108500.

3. **Ashurst JV, Dawson A.** Klebsiella Pneumonia. 2023 Jul 20. In: *StatPearls* [Internet]. Treasure Island (FL): StatPearls Publishing; 2024 Jan-. PMID: 30085546.
4. **Gadkowski LB, Stout JE.** Cavitory pulmonary disease. *Clin Microbiol Rev.* 2008 Apr;21(2):305-33, table of contents. doi: 10.1128/CMR.00060-07. PMID: 18400799; PMCID: PMC2292573.
5. **Jackson SA, Tung KT, Mead GM.** Multiple cavitating pulmonary lesions in non-Hodgkin's lymphoma. *Clin Radiol.* 1994 Dec;49(12):883-5. doi: 10.1016/s0009-9260(05)82882-x. PMID: 7828398.
6. **Urbanowski ME, Ordonez AA, Ruiz-Bedoya CA, Jain SK, Bishai WR.** Cavitory tuberculosis: the gateway of disease transmission. *Lancet Infect Dis.* 2020 Jun; 20(6):e117-e128. doi: 10.1016/S1473-3099(20)30148-1. Epub 2020 May 5. PMID: 32482293; PMCID: PMC7357333.
7. **Kaseb H, Gonzalez-Mosquera LF, Parsi M, Mewawalla P.** Lymphoplasmacytic Lymphoma. 2023 May 22. In: *StatPearls* [Internet]. Treasure Island (FL): StatPearls Publishing; 2024 Jan-. PMID: 30020728.