

UCLA

Proceedings of UCLA Health

Title

Anesthetic Management of a Patient with Acute Limb Ischemia in the Setting of Uncontrolled Hypertension

Permalink

<https://escholarship.org/uc/item/55g229x7>

Journal

Proceedings of UCLA Health, 24(1)

Authors

Borna, Reza

Chang, Evan

Publication Date

2020-04-03

CLINICAL VIGNETTE

Anesthetic Management of a Patient with Acute Limb Ischemia in the Setting of Uncontrolled Hypertension

Reza Borna, MD and Evan Chang, MD

Case

A 64-year-old man presented to the emergency department with right lower extremity ischemia after more than a week of worsening right leg numbness and weakness. The patient was a poor historian, and his evaluation was significant for acute RLE ischemia with neurovascular compromise, specifically occlusion of the right distal femoral artery. Vascular surgery advised emergent femoral cut-down and embolectomy given the high risk of limb loss. The patient was NPO for 8 hours, however left the hospital against medical advice for personal reasons. He returned 12 hours later with worsening leg pain and foot numbness, and was agreeable to emergency surgery. Unfortunately, he had eaten a full meal one hour before his return.

His vital signs included BP of 215/145 mmHg and HR of 85/min. We discussed the elevated risk for anesthetic complications with his recent meal, his elevated blood pressure and limited medical history. We placed a pre-induction arterial line and administered 2 mg midazolam and 30 mg of labetalol. The HR decreased to 70, although the blood pressure remained high, 205/130 mmHg. Room air arterial blood gas showed a pH of 7.30, PCO₂ of 36, PO₂ of 95, HCO₃⁻ of 20, and base excess of -5. Rapid sequence induction with propofol, succinylcholine, and fentanyl was performed, but he vomited before routine fasciculations secondary to succinylcholine. Oropharynx was suctioned as much as possible. Direct laryngoscopy was attempted, but the view was obstructed by gastric contents. The O₂ saturation dropped to 75% before glidescope intubation was successfully performed. Right internal jugular cordis was placed. Despite 1.5 MAC of sevoflurane, systolic blood pressure remained 200 mmHg and did not improve with another dose of labetalol. Bolus nitroglycerin was also without significant effect, but nicardipine drip reduced the blood pressure to 147/92 mmHg after 15 minutes.

Surgery performed a successful open thrombectomy of the following arteries: right common femoral, external iliac, superficial femoral, anterior tibial, and peroneal arteries (Figure 1). They also performed a four-compartment fasciotomy of the right lower extremity. At the end of surgery, the patient was able to follow commands. Blood gas demonstrated a pH of 7.35 with a base excess of -2. We extubated the patient and transferred him to the surgical intensive care unit, where he was discharged on postoperative day 3.



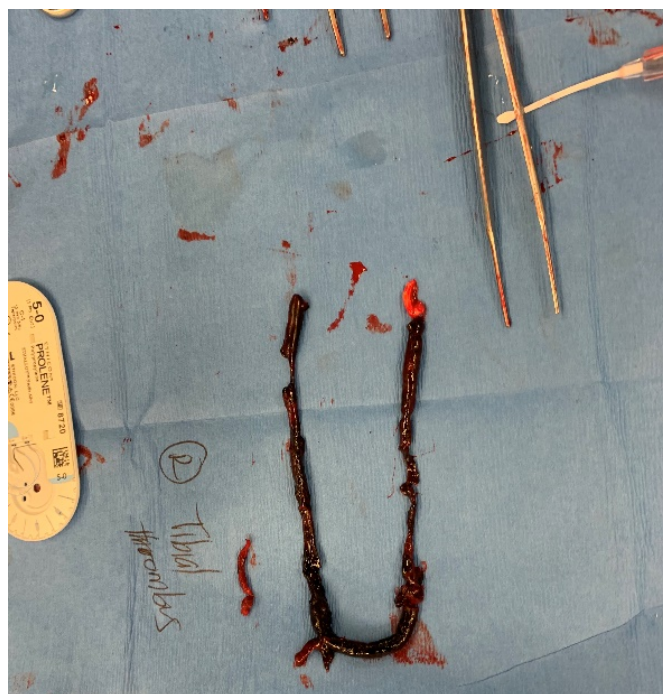

Figure 1. Thrombosis from right common femoral, external iliac, superficial femoral, anterior tibial and peroneal arteries.

Discussion

Acute limb ischemia is defined as a sudden decrease in limb perfusion that threatens limb viability, a surgical emergency.¹ Causes include acute thrombosis of a limb artery or bypass graft, embolism from the heart or diseased artery, dissection, and trauma.^{2,3} Acute and critical limb ischemia has significant morbidity and mortality and needs to be promptly recognized and treated to avoid amputation. Perfusion should be thoroughly assessed using multiple methods, and patients considered for revascularization (angioplasty or bypass surgery) to restore perfusion. Underlying conditions that need to be assessed and treated include cardiovascular disease, diabetes, and infection.³ A thorough medical history is important as vascular patients are amongst those with the highest perioperative risk.^{4,5} If a patient has acute leg ischemia, it is important to categorize the condition using the classification system devised by the Society of Vascular Surgery and International Society of Cardiovascular Surgery.^{3,6}

This case exemplifies an extremely high-risk patient (poor historian, poor follow up, no primary medical care, with presumed coexisting cardiovascular atherosclerosis), who initially declined emergency surgery, and then re-presented 12 hours later with a full stomach. Based on the classification of acute limb ischemia, he was category IIb which needed emergency revascularization to possibly salvage the extremity.^{3,6} Rapid sequence induction was performed, with the plan for direct laryngoscopy to quickly secure the airway. However, we ultimately needed the glidescope due to an unanticipated difficult airway. Treating his pain did not decrease his severely elevated blood pressure, requiring intraoperative nicardipine drip. We placed a central line in the event of massive blood loss or potential need for vasoactive support with ischemic reperfusion injury, although the remainder of the patient's course was unremarkable.

REFERENCES

1. **Norgren L, Hiatt WR, Dormandy JA, Nehler MR, Harris KA, Fowkes FG; TASC II Working Group.** Inter-Society Consensus for the Management of Peripheral Arterial Disease (TASC II). *J Vasc Surg.* 2007 Jan;45 Suppl S:S5-67. PubMed PMID: 17223489.
2. **Creager MA, Kaufman JA, Conte MS.** Clinical practice. Acute limb ischemia. *N Engl J Med.* 2012 Jun 7;366(23):2198-206. doi: 10.1056/NEJMcp1006054. Review. PubMed PMID: 22670905.
3. **Shishehbor MH.** Acute and critical limb ischemia: when time is limb. *Cleve Clin J Med.* 2014 Apr;81(4):209-16. doi: 10.3949/ccjm.81gr.13003. PubMed PMID: 24692439.
4. **Gerhard-Herman MD, Gornik HL, Barrett C, Barshes NR, Corriere MA, Drachman DE, Fleisher LA, Fowkes FG, Hamburg NM, Kinlay S, Lookstein R, Misra S, Mureebe L, Olin JW, Patel RA, Regensteiner JG, Schanzer A, Shishehbor MH, Stewart KJ, Treat-Jacobson D, Walsh ME.** 2016 AHA/ACC Guideline on the Management of Patients With Lower Extremity Peripheral Artery Disease: Executive Summary: A Report of the American College of Cardiology/American Heart Association Task Force on Clinical Practice Guidelines. *Circulation.* 2017 Mar 21;135(12):e686-e725. doi: 10.1161/CIR.0000000000000470. Epub 2016 Nov 13. Review. Erratum in: *Circulation.* 2017 Mar 21;135(12):e790. PubMed PMID: 27840332; PubMed Central PMCID: PMC5479414.
5. **Ellard L, Djaiani G.** Anaesthesia for vascular emergencies. *Anaesthesia.* 2013 Jan;68 Suppl 1:72-83. doi: 10.1111/anae.12048. Review. PubMed PMID: 23210558.
6. **Rutherford RB, Baker JD, Ernst C, Johnston KW, Porter JM, Ahn S, Jones DN.** Recommended standards for reports dealing with lower extremity ischemia: revised version. *J Vasc Surg.* 1997 Sep;26(3):517-38. Erratum in: *J Vasc Surg* 2001 Apr;33(4):805. PubMed PMID: 9308598.