# **UC** Irvine

# **Clinical Practice and Cases in Emergency Medicine**

### **Title**

Use of Ultrasound to Diagnose Pneumonia

### **Permalink**

https://escholarship.org/uc/item/3kk5260s

### **Journal**

Clinical Practice and Cases in Emergency Medicine, 1(2)

#### **Authors**

Monette, Derek L. Frasure, Sarah E.

### **Publication Date**

2017

### DOI

10.5811/cpcem.2017.1.33199

### **Supplemental Material**

https://escholarship.org/uc/item/3kk5260s#supplemental

## **Copyright Information**

Copyright 2017 by the author(s). This work is made available under the terms of a Creative Commons Attribution License, available at <a href="https://creativecommons.org/licenses/by/4.0/">https://creativecommons.org/licenses/by/4.0/</a>

Peer reviewed

# **IMAGES IN EMERGENCY MEDICINE**

# Use of Ultrasound to Diagnose Pneumonia

**Derek L. Monette, MD**Brigham and Women's Hospital, Department of Emergency Medicine, Boston,
Sarah E. Frasure, MD
Massachusetts

Section Editor: Rick A. McPheeters, DO

Submission history: Submitted November 19, 2016; Revision received December 21, 2016; Accepted January 23, 2017

Electronically published March 16, 2016

Full text available through open access at http://escholarship.org/uc/uciem cpcem

DOI: 10.5811/cpcem.2017.1.33199

[Clin Pract Cases Emerg Med. 2017;1(2):150-151.]

#### **CASE REPORT**

A 31-year-old female with a history of intravenous drug use presented to the emergency department with three days of fever, cough, and pleuritic pain. She denied orthopnea, leg swelling, chest pain, back pain, urinary frequency, sore throat, exotic travel, or recent hospitalization. Her vital signs were notable for tachycardia to 140 beats per minute. Her physical exam demonstrated left basilar crackles and a systolic murmur in the left upper sternal border. The emergency physician performed a point-of-care thoracic ultrasound (Image 1), and subsequently ordered a plain film of the chest (Image 2), which confirmed the diagnosis.

#### **DISCUSSION**

The patient was admitted for pneumonia to the medical service and provided with intravenous antibiotics. The patient was admitted to the medical service and provided with intravenous antibiotics. Blood cultures grew Streptococcus gordonii. A transthoracic echocardiogram demonstrated the presence of a tricuspid vegetation. She was presumed to have both a community-acquired pneumonia (CAP) and long-standing endocarditis. Pneumonia remains a common cause of death in the United States and is associated with considerable morbidity and mortality, particularly in elderly and immunocompromised patients. Common causes of pneumonia include Streptococcus pneumoniae and respiratory viruses. A growing body of literature demonstrates the superiority of thoracic ultrasound over plain radiography in the identification of pneumonia. Classic ultrasound findings of pneumonia include air or fluid bronchograms, focal B-lines, pleural effusions, and sub-pleural consolidations.<sup>2</sup> These unique findings were recognized by the emergency physician using point-of-care thoracic ultrasound, facilitating prompt diagnosis and treatment of pneumonia.

**Video 1.** This ultrasound video clip, performed by the emergency physician, demonstrates a sub-pleural consolidation with surrounding asymmetric B-lines, consistent with pneumonia.

**Video 2.** This comprehensive ECHO, performed by the cardiology service during the patient's admission, demonstrates a large tricuspid vegetation. *ECHO*, echocardiogram

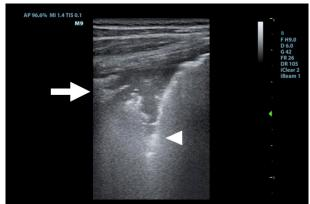

**Image 1.** This longitudinal image of the left chest wall, performed with a linear transducer (4-12 MHz), demonstrates both a subpleural consolidation (arrow) and hyperechoic B-lines (arrowhead) *MHz*, Megahertz

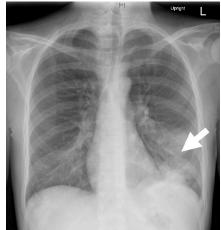

**Image 2.** This plain film of the chest demonstrates a left lower lobe consolidation (arrow).

Address for Correspondence: Sarah E. Frasure, MD, Brigham and Women's Hospital, Neville House – 236A, 75 Francis Street, Boston, MA 02115. Email: sarahfrasure@yahoo.com.

Conflicts of Interest: By the CPC-EM article submission agreement, all authors are required to disclose all affiliations, funding sources and financial or management relationships that could be perceived as potential sources of bias. The authors disclosed none.

Copyright: © 2017 Monette et al. This is an open access article distributed in accordance with the terms of the Creative Commons

Attribution (<u>CC BY 4.0</u>) License. See: <a href="http://creativecommons.org/licenses/by/4.0/">http://creativecommons.org/licenses/by/4.0/</a>

#### **REFERENCES**

- Jain S, Self WH, Wunderink RG, et al. Community-acquired pneumonia requiring hospitalization among U.S. adults. N Engl J Med. 2015;373(5):415-27.
- 2. Blaivas M. Lung ultrasound in evaluation of pneumonia. *J Ultrasound Med.* 2012;31(6):823-6.