

UCLA

Proceedings of UCLA Health

Title

A Spotted Zebra: An Unusual Presentation of Autoimmune Polyglandular Syndrome

Permalink

<https://escholarship.org/uc/item/32n0m3x1>

Journal

Proceedings of UCLA Health, 24(1)

Authors

Larson, Spencer

Goodman, Elizabeth

Publication Date

2020-04-23

CLINICAL VIGNETTE

A Spotted Zebra: An Unusual Presentation of Autoimmune Polyglandular Syndrome

Spencer Larson, MD and Elizabeth Goodman, MD

Introduction

Autoimmune polyglandular syndrome (APS) is characterized by impairment of multiple endocrine glands due to the loss of immune tolerance. Two predominant subtypes have been described. Type 1 is autosomal recessive and manifests in childhood with two of the three following: hypoparathyroidism, mucocutaneous candidiasis and Addison's disease.¹ Type 2 is more common and can occur throughout life, predominantly in women. Type 2 is typically defined by the presence of Addison's disease along with either type 1 diabetes or autoimmune thyroid disease. Others have proposed that type 1 diabetes and thyroid autoimmunity without adrenal insufficiency represents an important subtype.

Case Report

A 52-year-old woman with a past medical history of latent autoimmune adult diabetes, hypertension, and Hashimoto's thyroiditis presented to the emergency department with nausea, vomiting, fatigue and epigastric pain for 3 days along with diarrhea for 1 month. On exam, her epigastrium was tender with no blood on rectal exam. Her palms, soles and hard palate had

numerous brown hyperpigmented macules ranging from 2-7 mm. Her lab work was notable for a hemoglobin of 5.6 with a mean corpuscular volume of 125, a white blood cell count of 3 and platelet count of 80. The patient received 3 u packed red blood cells with an appropriate rise in her hemoglobin. Further lab testing revealed profound vitamin B12 deficiency (<50), normal folate, elevated homocysteine to 113 and methylmalonic acid to 38,980. Labs were also notable for an elevated LDH, low haptoglobin, negative Coomb's test and a hypo proliferative reticulocyte index. Cyanocobalamin repletion was started. Intrinsic factor and parietal cell antibodies later resulted positive confirming a diagnosis of pernicious anemia. Diarrhea evaluation was notable for positive IgG antibodies to anti-tissue transglutaminase but negative IgM. Patient's hemoglobin was stable and she was discharged, after two days.

As an outpatient, she subsequently underwent testing for adrenal insufficiency including AM cortisol, ACTH, 21-hydroxylase antibodies, co-syntropin stimulation test, and immunoglobulin levels all of which were within normal limits. With ongoing treatment with B12, her hyperpigmented lesions and her anemia improved.

Lab Data

Table 1. Laboratory data		
Hematology Wbc 3.0 k/cumm Neutro 22% Band 4% Lymph 74% Rbc 1.31 M/cumm Hb 5.6 g/dL Ht 16.4% MCV 125.2 fL MCH 43.0 pg RDW 33.4% PLT 80 k/cumm Retic pct 3.7% Abs Retic 56.6 x 10 ⁹ / L Haptoglobin <6 mg/dL LDH 1669 U/L DAT: negative Folate 37.2 ng/mL Vitamin B12 < 50 pg/mL Homocysteine 113.3 umol/L MMA 38980 nmol/L	Chemistry Na 137 mmol/L K 3.5 mmol/L Cl 103 mmol/L CO2 25 mol/L BUN 10 mg/dL Cr 0.77 mg/dL Glucose 62 mg/dL Ca 8.6 mg/dL Phos 3.0 mg/dL Albumin 3.9 g/dL Immunology: Intrinsic factor Ab: + Parietal cell Ab: + 1:160 titer tTG Ab IgA <1 u/mL tTG Ab IgG 7 U/mL IgA 420 mg/dL IgG 1430 mg/dL IgM 65 mg/dL	Diabetology HbA1c 6.0% GAD 65 Ab 7 IU/mL Insulin AutoAb <0.4 U/mL IA-2 Ab <0.8 U/mL C peptide 0.87 ng/mL Endocrinology Cortisol 8.4 mcg/dL ACTH stim test Cortisol 0 10.3 mcg/dL Cortisol 30 17.9 mcg/dL Cortisol 60 19.6 mcg/dL ACTH 30 pg/mL 21-hydroxylase Ab: Negative TSH 1.83 uIU/mL TPO Ab >600 IU/mL

Discussion

The patient's macrocytic anemia, combined with leukopenia and thrombocytopenia, were a result of pernicious anemia. Pernicious anemia is caused by autoantibodies that target intrinsic factor and/or gastric parietal cells resulting in interference with B12 absorption. All formed blood cell lines can be affected as B12 is essential in megaloblastic hematopoiesis.² Initial testing involves assessing for either low B12 or high MMA, after which autoantibodies are sent. Intrinsic factor antibodies are highly specific and can confirm the diagnosis.

This patient's pernicious anemia is part of a larger syndrome, specifically type 2 APS. Type 2 APS has been associated with numerous other autoimmune diseases including vitiligo, premature ovarian failure, myasthenia gravis, celiac disease, sarcoidosis, alopecia, IgA deficiency, hepatitis, and hypogonadism.^{3,4}

The patient's hyperpigmented rash posed an additional diagnostic dilemma. The improvement of this patient's lesions with repletion of B12 combined with subsequent testing revealing an intact adrenal axis, suggests that her hyperpigmentation was likely a consequence of her pernicious anemia.

In conclusion, we presented a woman with Type 1 diabetes and Hashimoto's thyroiditis with severe macrocytic anemia, and skin hyperpigmentation, ultimately found to have pernicious anemia resulting in severe B12 deficiency. This case highlights the importance of considering additional autoimmune diseases when following patients with multiple autoimmune endocrinopathies. While this patient had normal adrenal axis, undiagnosed autoimmune adrenalitis, presenting as Addisonian crisis, can be potentially fatal. Screening for adrenal insufficiency in patients with multiple features of APS is essential, along with ongoing surveillance.



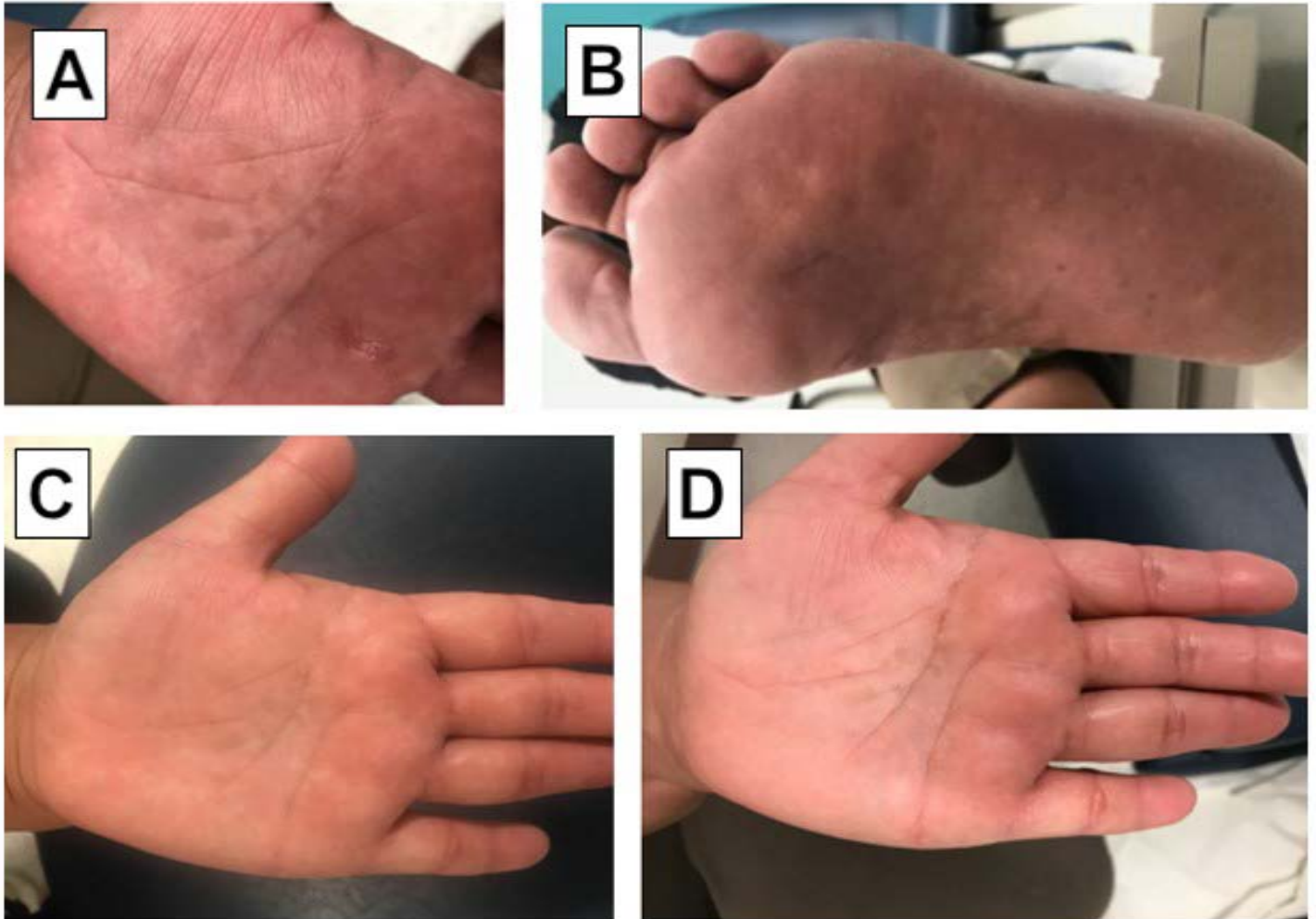

Figure 1. Hyperpigmentation hypothesized to be due to vitamin B12 deficiency. Images A&B are of her hand and foot immediately after hospitalization. C&D are pictures of her hand 8 and 9 months later, respectively, after B12 repletion and resolution of her anemia.

REFERENCES

1. **Husebye ES, Anderson MS, Kämpe O.** Autoimmune Polyendocrine Syndromes. *N Engl J Med.* 2018 Mar 22;378(12):1132-1141. doi: 10.1056/NEJMra1713301. Review. PubMed PMID: 29562162; PubMed Central PMCID: PMC6007870.
2. **Green R.** Vitamin B(12) deficiency from the perspective of a practicing hematologist. *Blood.* 2017 May 11;129(19):2603-2611. doi: 10.1182/blood-2016-10-569186. Epub 2017 Mar 30. Review. PubMed PMID: 28360040.
3. **Sperling M, Yau M.** Autoimmune Polyglandular Syndromes. 2017 Oct 29. In: Feingold KR, Anawalt B, Boyce A, Chrousos G, Dungan K, Grossman A, Hershman JM, Kaltsas G, Koch C, Kopp P, Korbonits M, McLachlan R, Morley JE, New M, Perreault L, Purnell J, Rebar R, Singer F, Trencle DL, Vinik A, Wilson DP, editors. *Endotext [Internet]*. South Dartmouth (MA): MDText.com, Inc.; 2000-. Available from <http://www.ncbi.nlm.nih.gov/books/NBK279152/> PubMed PMID: 25905375.
4. **Papadopoulos KI, Hallengren B.** Polyglandular autoimmune syndrome type III associated with coeliac disease and sarcoidosis. *Postgrad Med J.* 1993 Jan;69(807):72-5. PubMed PMID: 8446560; PubMed Central PMCID: PMC2399597.