UC Davis

Orthopaedic Surgery

Title

Retrospective Comparison of Two Posterior Spinal Decompression Procedures for Cervical Spondylotic Myelopathy

Permalink

https://escholarship.org/uc/item/2w4821sk

Authors

Bakr, Oussama Roberto, Rolando F

Publication Date

2022

Data Availability

The data associated with this publication are not available for this reason: N/A



Retrospective Comparison of Two Posterior Spinal Decompression Procedures for Cervical Spondylotic Myelopathy

Oussama Bakr, M.S. Rolando F. Roberto, M.D.

Department of Orthopaedic Surgery

Background | Methods

Are laminoplasty and laminectomy & fusion equally effective treatments for CSM?

Does laminoplasty lead to increased axial neck pain?



Figure 1.



Laminectomy & Fusion

144 Total Procedures

Follow-up length: 12-16 months (average)

80 Laminoplasty 64
Laminectomy & Fusion

Surgical Invasiveness

Hospital Stay | Mobility | Discharge

Complications

Opioid Requirements

Patient-Reported Scales | Function, Pain (presented here)

Radiographic Measurements

Costs Analysis

Results

Pre- and Postoperative Neck Pain

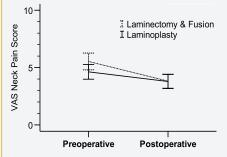

Figure 3. Patients reported neck pain using a 0-10 Visual Analog Scale (VAS). Error bars represent 95% confidence intervals.

- The average neck pain reported during the postoperative period (12-16 months) was significantly below preoperative levels in both groups (paired t-tests).
- Laminectomy & fusion group: pain decreased from 5.53 ± .37 to 3.82 ± .31, p < .001, Cohen's d = .745
- Laminoplasty group: pain decreased from 4.63 ± .32 to 3.78 ± 0.31, p = .003, Cohen's d = .345.

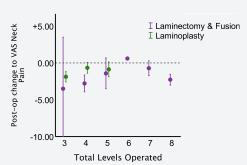

Effect of Surgery Size on Change to Neck Pain

Figure 4. The mean change in reported neck pain following surgery was plotted as a function of the total operative (vertebral) levels. Error bars represent 95% confidence intervals. No laminoplasty procedures were performed at 6 or more levels.

 There was no statistical difference in change to neck pain between treatment groups when 3, 4, or 5 vertebral levels were involved (unpaired t-tests, p > .05).

Conclusions

Both surgeries significantly improved neck pain.

For procedures involving 3-5 levels, both techniques improve pain similarly.

When C7 is involved, laminectomy and fusion may be more beneficial for reducing pain.

Laminoplasty is not associated with a greater incidence rate of new onset neck pain.

Radiographic, opioid data may help identify other differences relating to pain.

References

Figures 1 and 2. Images of cervical vertebrae adapted and altered by Oussama Bakr from www.anatomography.com under CC BY-SA 2.1 JP.