

UC Irvine

ICTS Publications

Title

Sustained activation of c-Jun N-terminal and extracellular signal-regulated kinases in port-wine stain blood vessels

Permalink

<https://escholarship.org/uc/item/2hz7k8s8>

Journal

Journal of the American Academy of Dermatology, 71(5)

ISSN

01909622

Authors

Tan, Wenbin
Chernova, Margarita
Gao, Lin
[et al.](#)

Publication Date

2014-11-01

DOI

10.1016/j.jaad.2014.07.025

Copyright Information

This work is made available under the terms of a Creative Commons Attribution License, available at <https://creativecommons.org/licenses/by/4.0/>

Peer reviewed



Published in final edited form as:

J Am Acad Dermatol. 2014 November ; 71(5): 964–968. doi:10.1016/j.jaad.2014.07.025.

Sustained activation of c-Jun N-terminal and extracellular signal-regulated kinases in port-wine stain blood vessels

Wenbin Tan, PhD^a, Margarita Chernova, BS^a, Lin Gao, MD, PhD^{a,d}, Victor Sun, MS^{a,b}, Huaxu Liu, MD, PhD^e, Wangcun Jia, PhD^a, Stephanie Langer, MD^a, Gang Wang, MD, PhD^d, Martin C. Mihm Jr, MD^c, and J. Stuart Nelson, MD, PhD^{a,b}

^aDepartment of Surgery, Beckman Laser Institute and Medical Clinic

^bDepartment of Biomedical Engineering, University of California—Irvine

^cDepartment of Dermatology, Brigham and Women's Hospital, Harvard Institute of Medicine, Boston

^dDepartment of Dermatology, Xijing Hospital, Fourth Military Medical University, Xi'an, Shaanxi

^eShandong Provincial Institute of Dermatology and Venereology, Jinan

Abstract

Background—Port-wine stain (PWS) is a congenital, progressive vascular malformation but the pathogenesis remains incompletely understood.

Objective—We sought to investigate the activation status of various kinases, including extracellular signal-regulated kinase, c-Jun N-terminal kinase, AKT, phosphatidylinositol 3-kinase, P70 ribosomal S6 kinase, and phosphoinositide phospholipase C γ subunit, in PWS biopsy tissues.

Methods—Immunohistochemistry was performed on 19 skin biopsy samples from 11 patients with PWS.

Results—c-Jun N-terminal kinase, extracellular signal-regulated kinase, and P70 ribosomal S6 kinase in pediatric and adult PWS blood vessels were consecutively activated. Activation of AKT and phosphatidylinositol 3-kinase was found in many adult hypertrophic PWS blood vessels but not in infants. Phosphoinositide phospholipase C γ subunit showed strong activation in nodular PWS blood vessels.

Limitation—Infantile PWS sample size was small.

Conclusion—Our data suggest a subsequent activation profile of various kinases during different stages of PWS: (1) c-Jun N-terminal and extracellular signal-regulated kinases are firstly and consecutively activated in all PWS tissues, which may contribute to both the pathogenesis and

© 2014 by the American Academy of Dermatology, Inc.

Correspondence to: Wenbin Tan, PhD, Department of Surgery, Beckman Laser Institute and Medical Clinic, University of California—Irvine, 1002 Health Sciences Rd, Irvine, CA 92617. wenbint@uci.edu.

Conflicts of interest: None declared.

Reprints not available from the authors.

progressive development of PWS; (2) AKT and phosphatidylinositol 3-kinase are subsequently activated, and are involved in the hypertrophic development of PWS blood vessels; and (3) phosphoinositide phospholipase C γ subunit is activated in the most advanced stage of PWS and may participate in nodular formation.

Keywords

AKT; c-Jun N-terminal kinase; extracellular signal-regulated kinase; mitogen-activated protein kinase; port-wine stain; vascular malformation

Port-wine stain (PWS) is a congenital, progressive vascular malformation of human skin involving the superficial vascular plexus that occurs in an estimated 3 to 5 children per 1000 live births.^{1–3} Recently a low-frequency somatic mutation in the guanine nucleotide-binding protein, G alpha subunit q gene (c.548G→A, p.R183Q) was found in PWS lesions, which resulted in an activation of extracellular signal-regulated kinase (ERK).⁴ However, the activation status of mitogen-activated protein kinase pathways has not yet been examined in PWS tissues. In this study, we attempted to investigate phosphorylation levels of various kinases, including ERK, c-Jun N-terminal kinase (JNK), AKT, phosphatidylinositol 3-kinase (PI3K), P70 ribosomal S6 kinase (P70S6K), mammalian target of rapamycin (mTOR), and phosphoinositide phospholipase C γ subunit (PLC- γ), in PWS biopsy tissues.

METHODS

The study was approved by the investigational review board at the University of California—Irvine. Deidentified pathological leftover samples or punch biopsy specimens from a selected PWS site and adjacent normal-appearing skin (0.5–1 cm away) were obtained from 11 patients with PWS. Nine hemangioma, 9 normal-appearing pediatric, and 5 normal-appearing adult skin samples were used as controls. The clinical history of PWS and hemangioma biopsy samples were listed in Table I. Immunohistochemistry was performed using routine procedures. The cellular immunoreactivity score was evaluated using a system reported by Populo et al.⁵

RESULTS AND DISCUSSION

Phosphorylated JNK (pJNK) was observed in the blood vessels of all 19 PWS biopsy samples from 9 adults and 2 infants (Fig 1, A and B, and Table II). In more advanced stages of PWS and 1 nodular sample, pJNK showed the highest immunoreactive score of 6 (Fig 2, A, and Table II). Thus, JNK activation levels appeared correlated to the progressive development of PWS. In the samples containing the edges of PWS lesion sites, scattered moderate JNK activation was found in the dermal superficial vascular plexus in the normal-appearing skin (n = 5 of 5) (Table II). We also found scattered, weak pJNK immunoreactive signals in the dermal superficial vascular plexus/capillary loops in some biopsy samples (n = 3 of 6) taken from the normal-appearing skin adjacent to PWS sites. These results indicated that pathological changes in blood vessels, eg, activation of JNK, happened before morphological abnormalities, eg, blood vessel dilation and skin color changes, in the adjacent areas of PWS lesion sites. JNK was also activated in hemangiomas; we found 8 of 9 hemangioma samples showed pJNK in the blood vessels.

Phosphorylated ERK (pERK) was found in 18 of 19 PWS biopsy samples from 10 patients; the exception being 1 infant (Fig 1, *C* and *D*, and Table II). The activated ERK was found in all hemangioma samples (n = 9), consistent with other reports.^{6,7} There was no significant activation of JNK or ERK in the control pediatric (n = 9) and adult (n = 5) skin samples. The trigger that activates JNK and ERK in PWS remains unknown. It may result from the guanine nucleotide-binding protein, G alpha subunit q (R183G) mutation, which has been postulated as the cause of PWS.⁴ In this study, both JNK and ERK appear to be the predominant activated kinases in PWS and hemangiomas, which is in agreement with the hypothesis that activation of ERK contributes to the pathogenesis of PWS.⁴ The guanine nucleotide-binding protein, G alpha subunit q (R183G) status in these 11 patients is unknown and will be characterized in a future study.

Phosphorylated P70S6K (pP70S6K) was observed in all PWS tissues with immunoreactive scores ranging from 4 to 6 (Table II). Phosphorylated AKT (pAKT) and PI3K (pPI3K) were found from 7 and 4, respectively, of 11 patients (Table II), but neither was activated in infant tissues. Phosphorylated PLC- γ (pPLC- γ) was found only in 2 nodular PWS but not in any other samples (Fig 2 and Table II). In both nodular PWS, all of the kinases we examined, except mTOR, showed medium to strong activation (Fig 2 and Table II). For the first time, our data have shown the kinase activation profiles in different stages of PWS: JNK and ERK are among the kinases that are first and consecutively activated, then AKT and PI3K, and finally PLC- γ . The subsequent activation of various kinases imply their specific roles in the different stages of PWS: (1) JNK and ERK contribute to both the pathogenesis and progressive development of PWS; (2) AKT and PI3K are involved in hypertrophy of PWS blood vessels; and (3) PLC- γ appears to play a role in nodular formation.

Acknowledgments

Supported by National Institutes of Health AR063766 (Dr Tan), AR47551 (Dr Nelson), and AR59244 (Dr Nelson), and the American Society for Laser Medicine and Surgery research grant F03.12 and F01.13 (Dr Tan).

We greatly appreciate the assistance of Dr Robert Edwards of the Pathology Department and Amanda Dickson of the Sue and Bill Gross Stem Cell Research Center at the University of California—Irvine during the histology image acquisition process experiments.

Abbreviations used

ERK	extracellular signal-regulated kinase
JNK	c-Jun N-terminal kinase
PI3K	phosphatidylinositol 3-kinase
PLC-γ	phosphoinositide phospholipase C γ subunit
PWS	port-wine stain

References

1. Mulliken, JB.; Young, AR. Vascular birthmarks—hemangiomas and malformations. Philadelphia (PA): WB Saunders Co; 1988.

2. Jacobs AH, Walton RG. The incidence of birthmarks in the neonate. *Pediatrics*. 1976; 58:218–22. [PubMed: 951136]
3. Pratt AG. Birthmarks in infants. *Arch Dermatol Syphilol*. 1953; 67:302–5.
4. Shirley MD, Tang H, Gallione CJ, Baugher JD, Frelin LP, Cohen B, et al. Sturge-Weber syndrome and port-wine stains caused by somatic mutation in GNAQ. *N Engl J Med*. 2013; 368:1971–9. [PubMed: 23656586]
5. Populo H, Vinagre J, Lopes JM, Soares P. Analysis of GNAQ mutations, proliferation and MAPK pathway activation in uveal melanomas. *Br J Ophthalmol*. 2011; 95:715–9. [PubMed: 20805136]
6. Arbiser JL, Bonner MY, Berrios RL. Hemangiomas, angio-sarcomas, and vascular malformations represent the signaling abnormalities of pathogenic angiogenesis. *Curr Mol Med*. 2009; 9:929–34. [PubMed: 19925405]
7. Arbiser JL, Weiss SW, Arbiser ZK, Bravo F, Govindajaran B, Caceres-Rios H, et al. Differential expression of active mitogen-activated protein kinase in cutaneous endothelial neoplasms: implications for biologic behavior and response to therapy. *J Am Acad Dermatol*. 2001; 44:193–7. [PubMed: 11174372]

CAPSULE SUMMARY

- The activation status of various mitogen-activated protein kinase pathways and their roles in port-wine stain pathogenesis are unknown.
- Our data suggest a subsequent activation profile of various mitogen-activated protein kinases during different stages of port-wine stain.
- Our results suggest that mitogen-activated protein kinase inhibitors may be potential agents for port-wine stain treatment.

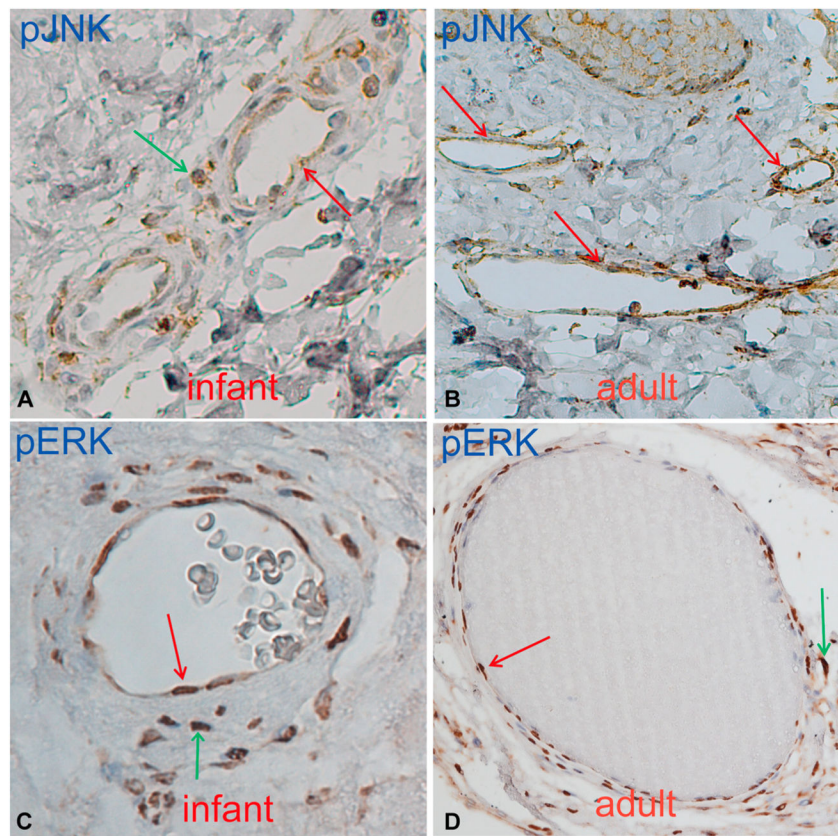

Fig 1. Activation of c-Jun N-terminal kinase (*JNK*) (**A** and **B**) and extracellular signal-regulated kinase (*ERK*) (**C** and **D**) in infant and adult port-wine stain blood vessels. Positive immunoreactive endothelial cells or blood vessels (*red arrows*). Positive immunoreactive pericytes (*green arrows*).

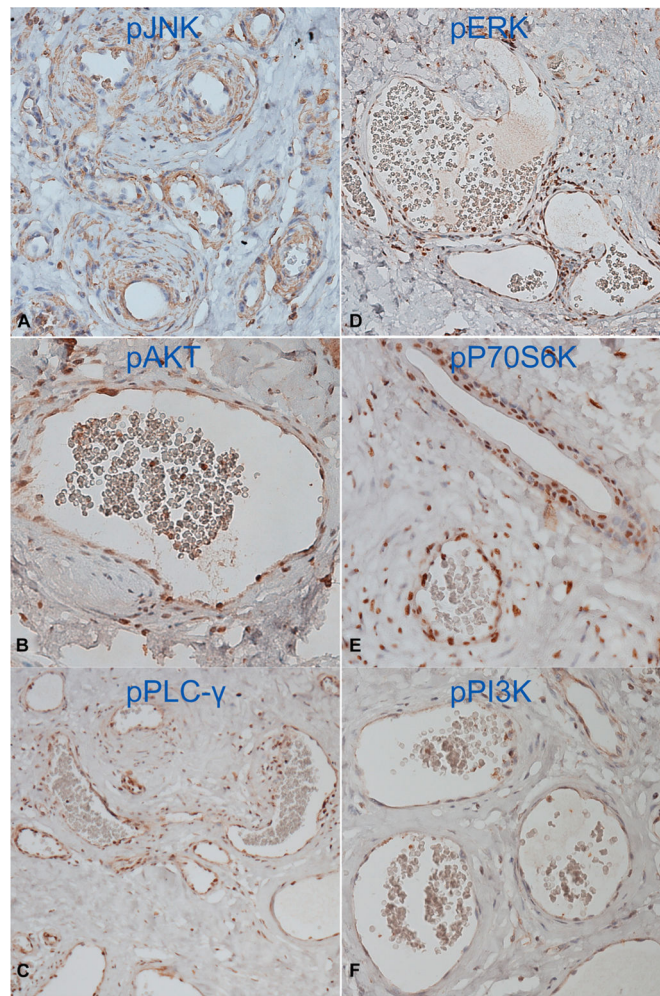

Fig 2. Activation of c-Jun N-terminal kinase (*JNK*) (**A**), AKT (**B**), phosphoinositide phospholipase C γ subunit (*PLC- γ*) (**C**), extracellular signal-regulated kinase (*ERK*) (**D**), P70 ribosomal S6 kinase (*P70S6K*) (**E**), and phosphatidylinositol 3-kinase (*PI3K*) (**F**) in all hypertrophic and dilated blood vessels from a nodular port-wine stain.

Table 1

Patient description of port-wine stain and hemangioma biopsy samples

Patient	Gender	Age	Diagnosis	Treatment history	Other vascular malformations
1	M	22 mo	PWS face	PDL	No
2	F	9 mo	PWS arm	None	No
3	M	41 y	PWS face	PDL	No
4	M	38 y	PWS face	PDL	No
5	M	38 y	PWS arm	PDL	No
6	F	56 y	PWS face	PDL	No
7	M	51 y	PWS face	None	No
8	F	13 y	PWS face	PDL	No
9	F	16 y	PWS face	None	No
10	M	27 y	PWS face	None	No
11	M	55 y	PWS face	None	No
12	M	6 mo	Proliferative hemangioma	Steroid, PDL	No
13	F	6 mo	Proliferative hemangioma	Topical antibiotics for ulceration	Yes
14	F	4 y	Involuting hemangioma	None	No
15	F	2 y	Involuting hemangioma	None	Yes
16	F	2 y	Involuting hemangioma	Topical beta-blockers	No
17	M	8 mo	Proliferative hemangioma	Topical antibiotics for ulceration	No
18	F	12 mo	Involuting hemangioma	None	Yes
19	F	1 y	Involuting hemangioma	None	Yes
20	F	3 y	Involuting hemangioma	None	No

F, Female; M, male; PDL, pulsed dye laser; PWS, port-wine stain.

Table II

The immunoreactive scores of phosphorylated various kinases in abnormal blood vessels from 11 patients with port-wine stain

Patient	Age	Sample	pJNK* (G7, 6254)	pERK* (E4, 7383)	pP70S6K* (A6, 8416)	pAKT* (7985-R)	pPI3K† (4228)	pmtOR† (49F9, 2976)	pPLC-γ† (2821)
1	Infant	Scalp	2	4	4	0	0	0	0
		Normal	1	0	4	0	0	0	0
2	Infant	Extremity	2	0	6	0	0	0	0
		Normal	0	0	6	0	0	0	0
3	Adult	Extremity	2	1	4	0	0	0	0
		Normal	0	0	4	0	0	0	0
4	Adult	Scalp	6	2	6	1	0	0	0
		Normal	1	0	6	0	0	0	0
5	Adult	Scalp	4	4	4	0	0	0	0
		Normal	1	0	4	0	0	0	0
6	Adult	Facial	4	6	6	4	2	0	0
		Normal	0	0	6	0	0	0	0
		Neck	4	6	6	4	1	0	0
7	Adult	Facial	4	6	6	6	2	0	0
		Extremity	4	6	6	4	2	0	0
8	Adult	Facial	4	4	6	0	0	0	0
		Edge	4	2	6	2	0	0	0
9	Adult	Facial	6	6	6	1	0	0	0
		Edge	6	6	6	0	0	0	0
10	Adult	Facial	6	6	6	1	0	0	0
		Edge	6	4	6	0	1	0	0
11	Adult	Facial	6	6	6	2	0	0	0
		Edge	6	4	6	2	2	0	0
		Nodular-1	6	6	6	4	4	0	6
		Nodular-2	4	4	2	2	2	0	2

Edge, Edge of port-wine stain lesion sites; nodular, nodular port-wine stain; normal, the adjacent normal-appearing skin (0.5–1 cm away from port-wine stain lesion sites).

* Antibodies from Santa Cruz Biotechnology, Inc, Santa Cruz, CA.

† Antibodies from Cell Signaling, Inc, Danvers, MA.