UC Davis UC Davis Previously Published Works

Title

Mycobacterium porcinum panniculitis in a cat from northern California.

Permalink

https://escholarship.org/uc/item/1mc634mz

Journal Journal of Feline Medicine and Surgery Open Reports, 11(1)

Authors

Lee, Mary Woerde, Dennis Reagan, Krystle <u>et al.</u>

Publication Date

2025

DOI

10.1177/20551169241298058

Peer reviewed

Case Report





Mycobacterium porcinum panniculitis in a cat from northern California

Journal of Feline Medicine and Surgery Open Reports 1–5

© The Author(s) 2025 Article reuse guidelines: sagepub.com/journals-permissions DOI: 10.1177/20551169241298058 journals.sagepub.com/home/jfmsopenreports

This paper was handled and processed by the American Editorial Office (AAFP) for publication in *JFMS Open Reports*

S Sage

Mary Ann Lee¹, Dennis J Woerde¹, Krystle L Reagan², Tatiana G Wolf³ and Jane E Sykes²

Abstract

Case summary A 9-year-old male castrated domestic shorthair cat from northern California was evaluated for a 12-month history of dermal and subcutaneous dermatitis in the inguinal region. Histopathologic examination of a biopsy revealed severe, chronic, multifocal to coalescing pyogranulomatous dermatitis and panniculitis, accompanied by ulceration and central necrosis. Aerobic bacterial culture of lesions yielded mycobacterial growth. Empiric antimicrobial therapy was initiated with doxycycline and marbofloxacin pending culture and susceptibility. Culture of a biopsy followed by *rpoB* gene sequencing at a mycobacterial reference laboratory yielded *Mycobacterium porcinum* after 6 weeks. Ten months after initial antimicrobial administration, the lesions resolved.

Relevance and novel information To date, in cats, *M porcinum* panniculitis has been reported from Ohio, Massachusetts and British Columbia in North America; two additional cases were reported from southeastern Australia. In humans, *M porcinum* infections have been reported from several states in the USA, predominantly in the Midwest and coastal south, but not from the west. This report extends the known spatial distribution of *M porcinum* to the western USA and strengthens its association with panniculitis in cats. It also demonstrates the need for prolonged incubation for diagnosis of some rapidly growing mycobacteria infections using culture.

Keywords: Mycobacteria; non-tuberculous; rapidly growing mycobacteria; pyogranulomatous; antimicrobial resistance

Accepted: 22 October 2024

Introduction

Mycobacterium species are aerobic, acid-fast bacteria with a lipid-rich cell wall of complex mycolic acids.^{1,2} *Mycobacterium* species can be broadly divided into two groups: *Mycobacterium tuberculosis* complex (MTBC) organisms, including *M tuberculosis*, *M bovis* and *M microti*; and non-tuberculosis mycobacteria (NTM). The NTM, in turn, consists of slow-growing NTM (including *M avium* complex), rapidly growing NTM (RGM) and fastidious mycobacteria, such as *M lepraemurium*.^{1,3} The RGM are so-named because growth in culture is generally detectable within 7 days.⁴ The RGM are responsible for most cutaneous mycobacterioses in cats. Transmission is thought to occur through cutaneous inoculation, such as after fighting injuries or other wounds, with a tropism for adipose tissue.^{1,5} The RGM species of clinical significance in cats include those that belong to the *M* fortuitum complex and the *M* smegmatis complex, which are ubiquitously found in soil or water.^{6,7} These were the most frequent isolates in a 2021 study from northern California.⁸ The most commonly affected

 ¹Veterinary Medical Teaching Hospital, School of Veterinary Medicine, University of California-Davis, CA, USA
 ²Department of Medicine and Epidemiology, School of Veterinary Medicine, University of California-Davis, CA, USA
 ³VDx Veterinary Diagnostics, Davis, CA, USA

Corresponding author:

Jane E Sykes BVSc(Hons), PhD, MPH, MBA, DACVIM (SAIM), Department of Medicine and Epidemiology, University of California-Davis, 2108 Tupper Hall, Davis, CA 95616, USA Email: jesykes@ucdavis.edu

Creative Commons Non Commercial CC BY-NC: This article is distributed under the terms of the Creative Commons Attribution-NonCommercial 4.0 License (https://creativecommons.org/licenses/by-nc/4.0/) which permits non-commercial use, reproduction and distribution of the work without further permission provided the original work is attributed as specified on the SAGE and Open Access pages (https://us.sagepub.com/en-us/nam/open-access-at-sage). sites are the inguinal skin and subcutaneous tissues. Lesions consist of subcutaneous abscesses and non-healing ulcers with fistulous tracts, collectively referred to as mycobacterial panniculitis.^{5,7} Treatment requires prolonged courses of antimicrobial therapy.⁹

M porcinum is an RGM originally isolated from pigs.¹⁰ To the authors' knowledge, only two reports describe successful treatment of *M porcinum* infection in cats: one from British Columbia, Canada, and one from Ohio, USA.^{11,12} Two additional infections were reported from southeastern Australia and one from Massachusetts, USA.^{13,14} In humans, *M porcinum* infection has been associated with wound infections, healthcare-associated infections, catheter-related bacteremia and osteomyelitis.^{4,10,15–17} While human cases have been reported from several states in the USA, to the authors' knowledge, none have been reported from the western USA. Here, we describe the clinical characteristics, diagnosis and successful treatment of a cat from northern California, USA, with *M porcinum* panniculitis.

Case description

A 9-year-old male castrated domestic shorthair indoor/ outdoor cat was evaluated for a 12-month history of subcutaneous nodular lesions. When first evaluated by the referring veterinarian, there were multiple, semi-firm subcutaneous nodules that measured 1-2cm in the inguinal region. The cat was treated with cefovecin (8mg/kg SC once). The nodules remained unchanged. Five months later, histopathologic examination of a skin biopsy revealed severe, chronic, multifocal to coalescing pyogranulomatous dermatitis and panniculitis, accompanied by ulceration and central necrosis (Figure 1). No microorganisms were detected with hematoxylin and eosin, Fite-Faraco acid-fast stain, Grocott-Gomori's methenamine silver stain or periodic acid-Schiff stain. Three months later, aerobic bacterial skin culture of a subcutaneous nodule in the inguinal region yielded a *Mycobacterium* species on a sheep blood agar media after 8 days of incubation. A referral was then made to the University of California-Davis Veterinary Medical Teaching Hospital (VMTH).

On examination at the VMTH, the cat was bright, alert and responsive with normal vital parameters and a body condition score of 9/9. Five skin lesions were noted in the ventral abdominal and inguinal region, each measuring 1-3 cm in diameter. Three lesions were subcutaneous, firm and moveable with an irregular texture, and two were flat, cutaneous, freely moveable plaque-like lesions with multifocal crusting (Figure 2). A complete blood count (CBC) revealed mild leukocytosis (14,090 cells/µl; reference interval [RI] 4500-14,000) characterized by neutrophilia (10,750/µl; RI 2000-9000). A serum biochemistry panel revealed hyperglobulinemia (5.8g/ dl; RI 2.8-5.4). A urinalysis revealed a urine specific gravity of 1.048 with inactive sediment. Abdominal ultrasound examination and thoracic radiographs were unremarkable. Punch biopsies of affected skin and subcutaneous tissue were sent to a mycobacterial reference laboratory (National Jewish Health Advanced Diagnostic Laboratories, Denver, CO, USA) for culture and susceptibility testing using broth microdilution. Antimicrobial therapy with doxycycline (6.6 mg/kg PO q12h) and marbofloxacin (2.6 mg/kg PO q24h) were started, pending culture and susceptibility. On the sixth week of incubation, culture yielded M porcinum as identified using PCR sequencing of the rpoB gene. Susceptibility results are shown in Table 1.

Based on clinical response, doxycycline and marbofloxacin were continued, and lesions resolved over 9 months (Figure 3). Doxycycline was then discontinued and marbofloxacin continued for 2 months. Serial monitoring of hematology and biochemistry results during treatment revealed resolution of neutrophilia and hyperglobulinemia. Three months after marbofloxacin was

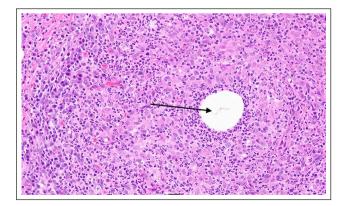

Figure 1 Histopathology image showing a pyogranuloma centered around an adipocyte with intralesional filamentous bacteria (arrow) (hematoxylin and eosin stain, \times 20 magnification)

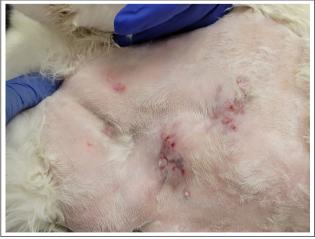

Figure 2 Inguinal region of a cat infected with *Mycobacterium porcinum* on initial examination at the referring hospital. Multifocal ulcerative cutaneous lesions are present

discontinued (14 months after starting treatment), the owner noted a new skin lesion on the cat's ventral abdomen, where previous lesions had been present. Physical examination revealed a 0.5 cm focal area of mild erythema and superficial thickening of the skin. Skin biopsies and cultures were not performed. Marbofloxacin was recommenced (2.5 mg/kg PO q24h); 4 weeks later, the lesion had

 Table 1
 Results of antimicrobial susceptibility tests

 for Mycobacterium porcinum determined by broth
 microdilution

Antimicrobial	Broth microdilution (µg/ml)	Interpretation
Amikacin Augmentin Azithromycin Cefepime Cefotaxime Ciprofloxacin Clarithromycin Clofazimine Doxycycline Gentamicin Imipenem Linezolid Moxifloxacin Tobramycin Trimethoprim/	16 32/16 32 32 64 2 2 ≤0.5 8 8 8 8 8 8 1 8 8 1	S NI NI NI I S NI R NI I S S R S
sulfamethoxazole		

I = intermediate; R = resistant; NI = no Clinical and Laboratory Standards Institute interpretative guidelines for humans and this antibiotic/organism combination; S = susceptible

resolved. Marbofloxacin was continued for an additioanl 4 weeks. An examination at the VMTH 32 months after initial presentation revealed no new lesions, after which time the cat was lost to follow-up.

Discussion

Mycobacterial infections in cats occur sporadically and can be challenging to diagnose and treat.^{1,9} This is the first report of M porcinum panniculitis in a cat from California, USA. The clinical signs were consistent with previous reports of mycobacterial panniculitis in cats.¹⁸ Initially isolated from submandibular lymphadenitis in pigs, *M porcinum* belongs to the *M fortuitum* complex, a group of closely related RGM species, including M fortuitum, M peregrinum, M porcinum and M septicum.^{1,10,19} In humans, M porcinum infections have been recognized in association with wound infections and healthcareassociated infections in multiple states in the USA,4,10,15-17 including a 2018 outbreak of 101 vaccine-site infections associated with workplace vaccination of humans in Indiana, Kentucky and Ohio,¹⁶ but not from the western USA.

Outdoor access may be a risk factor for mycobacterial infections in cats. In the UK, only 2% of 339 cats with mycobacterial disease had an indoor-only lifestyle.¹⁸ The cat in this report had both indoor and outdoor access. While a fight or a penetrating injury was not directly observed, the mode of transmission was suspected to be cutaneous inoculation. Obesity may have increased the risk of infection due to the proclivity of mycobacteria for adipose tissue.^{5,7}

Treatment of NTM infections typically requires several months of antimicrobial therapy,^{18,20} with resolution

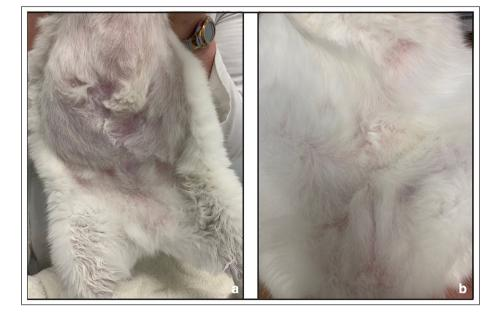

Figure 3 (a) Ventral abdomen and inguinal region after 6 weeks of antimicrobial therapy. (b) Ventral abdomen and inguinal region after 16 weeks of antimicrobial therapy

of clinical signs requiring a median of 7 months of therapy in one study.²⁰ In the cat described in this report, therapy with doxycycline and marbofloxacin was commenced while awaiting culture and susceptibility. Treatment with pradofloxacin and doxycycline was associated with resolution of M porcinum infection in a cat from Canada.¹¹ Another cat with M porcinum panniculitis from Ohio was successfully treated with marbofloxacin and doxycycline.12 Combination therapy consisting of doxycycline and fluoroquinolone has been recommended for RGM panniculitis.13,21 Combination therapy may reduce the chance of selection for resistant strains. In the case reported here, doxycycline and marbofloxacin were chosen based on previously published reports of successful treatment and clinical suspicion of RGM.8 Although the dose of marbofloxacin was lower than label recommendations, it was selected based on recommendations in the ABCD mycobacteriosis guidelines;9 given the cat's obesity, dose per lean body weight was likely sufficient, as supported by the response to treatment. Given predicted resistance to doxycycline based on susceptibility testing, doxycycline could have been discontinued earlier to optimize antimicrobial stewardship; however, the attending clinician initially chose to continue both drugs based on the following: (1) the response to and recommendations for combination therapy; (2) the fact that for mycobacteria, breakpoints for companion animals do not exist and susceptibility test results do not always correlate with clinical response; and (3) susceptibility can differ when drugs for which resistance is predicted are used in combination owing to synergistic effects. Although susceptibility testing indicated that other options for combination therapy existed (ie, clarithromycin or trimethoprim/sulfamethoxazole), these options were associated with added expense and logistical challenges, given the COVID-19 lockdown processes in place at the time, as well as the potential for other adverse effects, including the difficulties of administering trimethoprim/sulfamethoxazole to cats. Considering the susceptibility test results, when all lesions had resolved, doxycycline was discontinued to reduce the need for twice daily therapy and possible adverse effects of doxycycline (such as hepatopathy). Ideally, combination therapy should have continued for the duration of treatment. Based on predicted susceptibility to moxifloxacin, pradofloxacin may have been preferable to marbofloxacin due to its dual-site mechanism of action, which reduces the potential for selection of resistant bacteria;²² however, for financial reasons, marbofloxacin was chosen. This case illustrates some of the challenges that relate to administering treatment to cats with mycobacterial infections for prolonged periods, and the need for novel approaches to treatment and prevention of these conditions.

The absence of acid-fast bacteria on histopathologic examination is consistent with the low sensitivity of acid-fast staining for RGM infections.1,23-25 This may be due to the removal of tissue lipid during routine processing, strong decolorization of the acid during the staining process, low organism loads and variable mycolic acid expression in RGM.^{5,23,26} The slow growth of the isolate in this case was notable; culture in other cases of *M porcinum* panniculitis in cats yielded growth within several days.^{11,14} We described the slow growth of another RGM, M thermoresistibile, in a cat with mycobacterial panniculitis.²⁷ In the case reported here, contamination was unlikely given the consistent clinical presentation, previous isolation of a mycobacteria by the referring veterinarian and treatment response. Given that growth was reported to the referring veterinarian after 8 days, slow growth on the second attempt may have reflected low organism numbers. Culture of deeper layers of adipose tissue rather than the dermis may have been more rewarding. Regardless, this case illustrates the possibility of slow growth and the importance of prolonged incubation, potentially in specialized media, for some RGM. PCR testing on a biopsy specimen may have aided in a more rapid diagnosis but was not carried out owing to previous isolation of a mycobacteria by the referring veterinarian and our interests in obtaining susceptibility test results.

Conclusions

This report extends the known spatial distribution of *M porcinum* to the western USA and strengthens its association with panniculitis in cats. It demonstrates the need for prolonged incubation for the diagnosis of some RGM infections using culture. Because mycobacterial infections are sporadic, case reports such as this contribute to our progressive understanding that risk factors, approach to diagnosis, disease manifestations and antimicrobial susceptibility vary with mycobacterial species. Such knowledge aids clinicians in optimal approaches to diagnosis, treatment and prevention of mycobacterial infections in cats.

Conflict of interest The authors declared no potential conflicts of interest with respect to the research, authorship, and/or publication of this article.

Funding The authors received no financial support for the research, authorship, and/or publication of this article.

Ethical approval The work described in this manuscript involved use of non-experimental (owned or unowned) animals. Established internationally recognized high standards ('best practice') of veterinary clinical care for the individual patient were always followed and/or this work involved the use of cadavers. Ethical approval from a committee was therefore not specifically required for publication in *JFMS Open*

Reports. Although not required, where ethical approval was still obtained, it is stated in the manuscript.

Informed consent Informed consent (verbal or written) was obtained from the owner or legal custodian of all animal(s) described in this work (experimental or non-experimental, including cadavers, tissues and samples) for all procedures undertaken (prospective or retrospective studies). No animals or people are identifiable within this publication, and therefore additional informed consent for publication was not required.

ORCID iD Mary Ann Lee iD https://orcid.org/0000-0001-6052-5288

Krystle L Reagan (D https://orcid.org/0000-0003-3426-6352 Jane E Sykes (D https://orcid.org/0000-0002-6814-9835

References

- O'Brien CR, O'Halloran C, Gunn-Moore DA, et al. Mycobacterial infections. In: Sykes JE (ed). Greene's infectious diseases of the dog and cat. St Louis, MO: Elsevier, 2022, pp 723–749.
- 2 Pawełczyk J and Kremer L. The molecular genetics of mycolic acid biosynthesis. *Microbiol Spectr* 2014; 2. DOI: 10.1128/microbiolspec.MGM2-0003-2013.
- 3 O'Halloran C and Gunn-Moore D. Mycobacteria in cats: an update. *In Pract* 2017; 39: 399–406.
- 4 Han XY, Dé I and Jacobson KL. Rapidly growing mycobacteria: clinical and microbiologic studies of 115 cases. Am J Clin Pathol 2007; 128: 612–621.
- 5 Gross T, Ihrke P, Walder E, et al. Opportunistic mycobacterial infection caused by rapidly growing mycobacteria. In: Skin diseases of the dog and cat. Oxford: Blackwell Science, 2005, pp 283–236.
- 6 Lotti T and Hautmann G. Atypical mycobacterial infections: a difficult and emerging group of infectious dermatoses. Int J Dermatol 1993; 32: 499–501.
- 7 Malik R, Wigney DI, Dawson D, et al. Infection of the subcutis and skin of cats with rapidly growing mycobacteria: a review of microbiological and clinical findings. J Feline Med Surg 2000; 2: 35–48.
- 8 Munro MJ, Byrne BA and Sykes JE. Feline mycobacterial disease in northern California: epidemiology, clinical features, and antimicrobial susceptibility. *J Vet Intern Med* 2021; 35: 273–283.
- 9 Lloret A, Hartmann K, Pennisi MG, et al. Mycobacterioses in cats: ABCD guidelines on prevention and management. J Feline Med Surg 2013; 15: 591–597.
- 10 Tsukamura M, Nemoto H and Yugi H. Mycobacterium porcinum sp. nov., a porcine pathogen. Int J Syst Evol Microbiol 1983; 33: 162–165.
- 11 Cox A and Udenberg TJ. *Mycobacterium porcinum* causing panniculitis in the cat. *Can Vet J* 2020; 61: 39–43.
- 12 Brown R. Mycobacterial infection in a cat. https://today sveterinarynurse.com/dermatology/mycobacterial-infection-in-a-cat/ (2023, accessed 3 April 2024).

- 13 Govendir M, Norris JM, Hansen T, et al. Susceptibility of rapidly growing mycobacteria and Nocardia isolates from cats and dogs to pradofloxacin. Vet Microbiol 2011; 153: 240–245.
- 14 Mannion A, McCollester T, Sheh A, et al. Draft genome sequence of a *Mycobacterium porcinum* strain isolated from a pet cat with atypical mycobacterial panniculitis. *Microbiol Resour Announc* 2020; 9. DOI: 10.1128/MRA.00006-20.
- 15 Wallace RJ, Jr, Brown-Elliott BA, Wilson RW, et al. Clinical and laboratory features of Mycobacterium porcinum. J Clin Microbiol 2004; 42: 5689–5697.
- 16 Blau EF, Flinchum A, Gaub KL, et al. Mycobacterium porcinum skin and soft tissue infections after vaccinations – Indiana, Kentucky, and Ohio, September 2018– February 2019. MMWR Morb Mortal Wkly Rep 2021; 70: 1472–1477.
- 17 Oda G, Winters MA, Pacheco SM, et al. Clusters of nontuberculous mycobacteria linked to water sources at three Veterans Affairs medical centers. *Infect Control Hosp Epidemiol* 2020; 41: 320–330.
- 18 Gunn-Moore DA, McFarland SE, Schock A, et al. Mycobacterial disease in a population of 339 cats in Great Britain:
 II. Histopathology of 225 cases, and treatment and outcome of 184 cases. J Feline Med Surg 2011; 13: 945–952.
- 19 Brown-Elliott BA and Wallace RJ, Jr. Mycobacterium: clinical and laboratory characteristics of rapidly growing mycobacteria. In: Jorgensen JH, Pfaller MA, Carroll KC, et al. (eds). Manual of clinical microbiology. Washington, DC: ASM Press, 2015, pp 595–612.
- 20 Horne KS and Kunkle GA. Clinical outcome of cutaneous rapidly growing mycobacterial infections in cats in the south-eastern United States: a review of 10 cases (1996– 2006). J Feline Med Surg 2009; 11: 627–632.
- 21 Gunn-Moore DA. Feline mycobacterial infections. Vet J 2014; 201: 230–238.
- 22 Sykes JE and Blondeau JM. Pradofloxacin: a novel veterinary fluoroquinolone for treatment of bacterial infections in cats. *Vet J* 2014; 201: 207–214.
- 23 Laga AC, Milner DA, Jr and Granter SR. Utility of acid-fast staining for detection of mycobacteria in cutaneous granulomatous tissue reactions. *Am J Clin Pathol* 2014; 141: 584–586.
- 24 Crothers JW, Laga AC and Solomon IH. Clinical performance of mycobacterial immunohistochemistry in anatomic pathology specimens? *Am J Clin Pathol* 2021; 155: 97–105.
- 25 Riello FN, Brígido RT, Araújo S, et al. Diagnosis of mycobacterial infections based on acid-fast bacilli test and bacterial growth time and implications on treatment and disease outcome. BMC Infect Dis 2016; 16: 142. DOI: 10.1186/s12879-016-1474-6.
- 26 Butler WR and Guthertz LS. Mycolic acid analysis by high-performance liquid chromatography for identification of Mycobacterium species. Clin Microbiol Rev 2001; 14: 704–726.
- 27 Vishkautsan P, Reagan KL, Keel MK, et al. Mycobacterial panniculitis caused by Mycobacterium thermoresistibile in a cat. JFMS Open Rep 2016; 2. DOI: 10.1177/205 5116916672786.