

UC Davis

Dermatology Online Journal

Title

Basal cell carcinomas in a young woman with Steinert's disease.

Permalink

<https://escholarship.org/uc/item/15k425wz>

Journal

Dermatology Online Journal, 20(8)

Authors

Miraglia, E
Cantisani, C
Giustini, S
[et al.](#)

Publication Date

2014

DOI

10.5070/D3208023530

Copyright Information

Copyright 2014 by the author(s). This work is made available under the terms of a Creative Commons Attribution-NonCommercial-NoDerivatives License, available at <https://creativecommons.org/licenses/by-nc-nd/4.0/>

Peer reviewed

Case Presentation

Basal cell carcinomas in a young woman with Steinert's disease.

Miraglia E. MD¹, Cantisani C. MD¹, Giustini S. PhD¹, Ambrifi M. MD¹, Soda G. MD², Calvieri S. MD¹

Dermatology Online Journal 20 (8): 7

¹Department of Dermatology, University of Rome "Sapienza", Policlinico Umberto I, Viale del Policlinico, 155 Rome, Italy.

²Department of Molecular Medicine, University of Rome "Sapienza", Policlinico Umberto I, Viale del Policlinico, 155 Rome, Italy.

Correspondence:

Dr. Emanuele Miraglia
Departement of Dermatology
Viale del Policlinico, N.155, Rome, 00161,Italy
Tel. +393478611484
e-mail: emanuele.miraglia@hotmail.it

Abstract

Steinert's disease or Myotonic dystrophy type I (DM1) is an autosomal dominant disease characterized by myotonia, muscular dystrophy, cataracts, hypogonadism, frontal balding, and electrocardiographic alterations. Several tumors have been associated with DM1 such as pilomatricoma, thymomas and insulinomas. Herein, we describe the unusual onset of multiple basal cell carcinomas in a young woman with DM1.

Keywords: Steinert's disease, basal cell carcinomas, dermoscopy.

Introduction

Myotonic dystrophy type I (DM1; MIM 160900), also called Steinert's disease, is an autosomal dominant disease characterized by myotonia, muscular dystrophy, cataracts, hypogonadism, frontal balding, and electrocardiographic alterations. It is the most common form of adult onset muscular dystrophy, with an incidence of approximately 13.5 per 100 000 live births [1].

In DM1 there is a triplet repeat of cytosine–thymine–guanine (CTG) in the DMPK gene located on chromosome 19q13.3.

Several tumors have been associated with DM1. The best known is pilomatricoma, but other benign and malignant neoplasms, including thymomas, pleomorphic parotic adenomas, insulinomas, testicular cancers, laryngeal squamous cell carcinomas, endometrioid ovarian carcinomas, and gastric as well as sigmoid colon adenocarcinomas have also been reported [2].

We report herein the extraordinary occurrence of multiple basal cell carcinomas (BCCs) in a female adolescent with DM1.

Case synopsis

An 18-year-old woman presented with a chief complaint of a new, asymptomatic growth that had enlarged since its appearance a month earlier in a pre-existing well circumscribed pigmented lesion on her right parasternal region. She had Fitzpatrick skin type IV with a tendency to tan easily and not to burn. The patient reported a diagnosis of DM1 confirmed by a genetic study, although she had relatively mild disability from the disease. Several members of her family also had myotonic dystrophy. One year ago, two skin lesions had been removed (left breast and abdominal region) that were diagnosed

histologically as basal cell carcinomas. There was no history of either sun bed usage or excessive sun exposure. In addition, we excluded a diagnosis of Gorlin-Goltz because there were no diagnostic manifestations of this syndrome. Routine laboratory tests, electrocardiograms and eye examinations were normal.

Clinical examination revealed a smooth, palpable glistening pearly translucent papule arising within a pre-existing atypical appearing nevus, measuring 0.4x0.5 cm in diameter. The new papule had irregular borders and variegated shades of pigment (Figure 1). The dermoscopic evaluation showed small branching vessels, lobulated leaf-like brown areas, and a reticulate and well-demarcated pigmented network adjacent to the raised portion of the lesion (Figure 2). These dermoscopic findings were suggestive for a basal cell carcinoma and an adjacent benign nevus. The papule was completely excised and submitted en toto for histopathology.



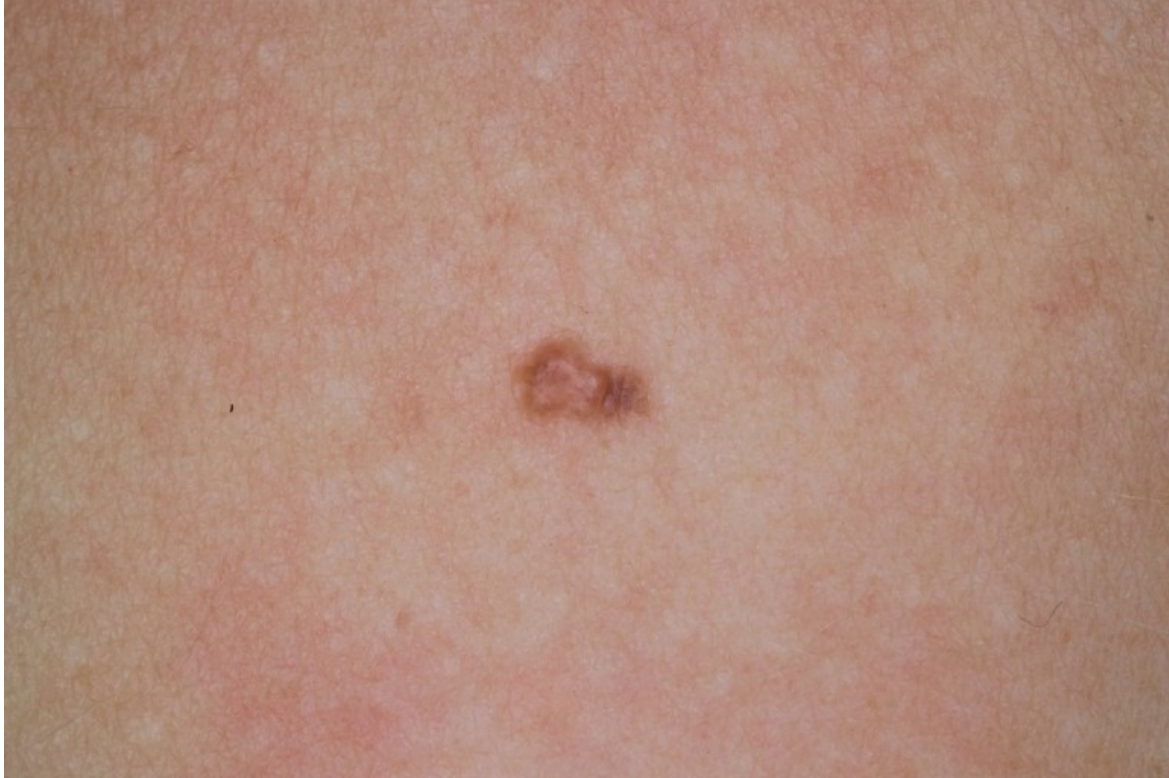

Figure 1. Clinical picture of basal cell carcinoma in a girl with Steinert's disease



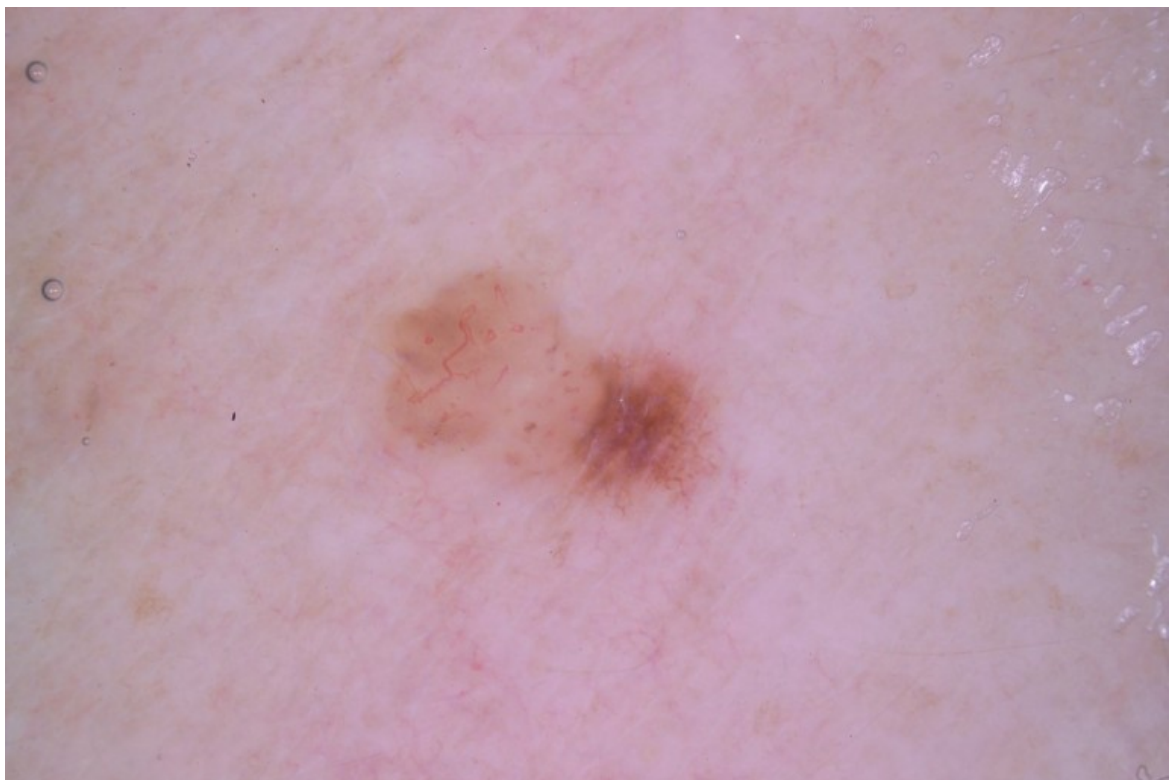

Figure 2. Dermatoscopic image: small branching vessels and lobulated leaf-like brown areas with a reticulate pigmented network adjacent to the papular portion of the lesion

Histopathologic findings revealed proliferating basaloid cells in strands and basaloid islands invading the dermis. The peripheral cells of the basaloid islands have a characteristic “palisading” arrangement with speckled pigmentation suggestive of a pigmented basal cell carcinoma.

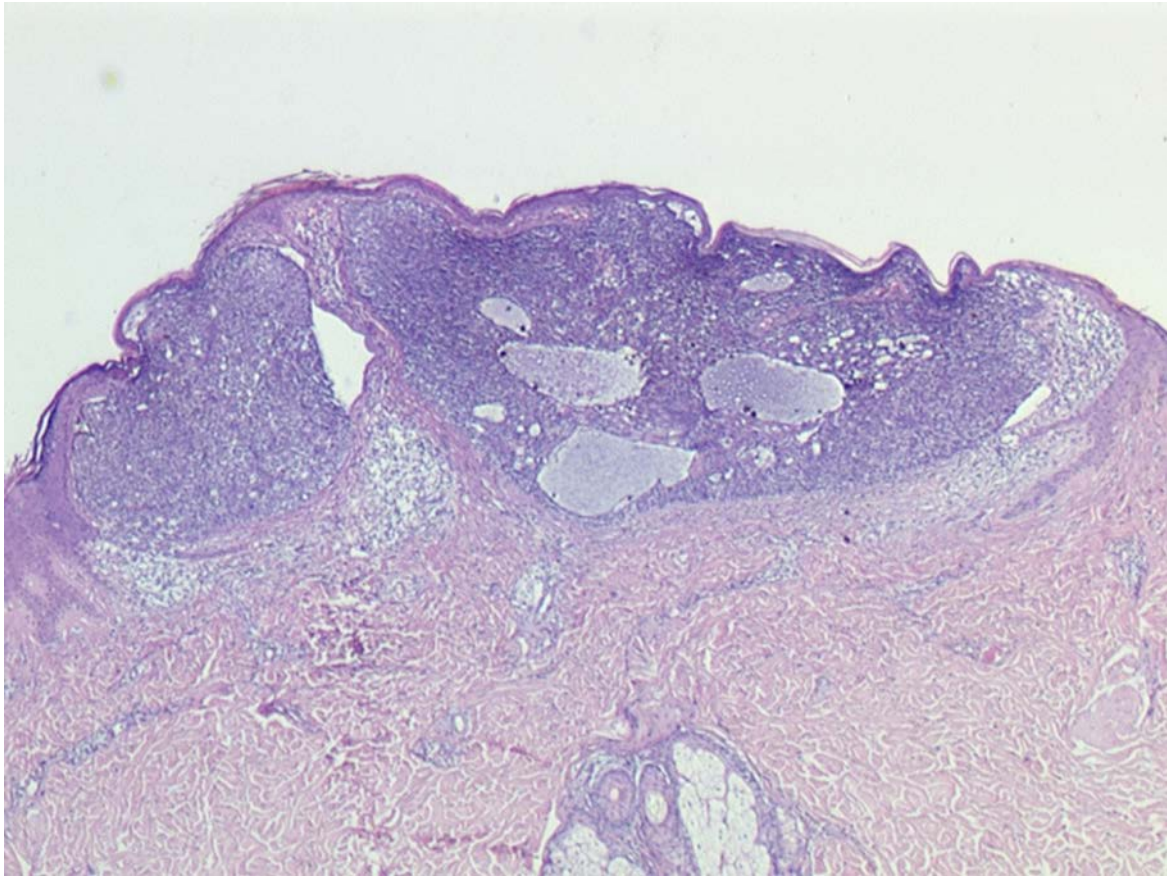

Figure 3. Proliferating basaloid cells in strands and basaloid islands invading the dermis.

In the medical literature, only other five cases of this rare association have been reported; in all cases, however they were adult patients (34-62 years) [1, 3-6]. Our case is the youngest reported to date. BCCs rarely develop in young persons because 95% of these neoplasms affect people over 35 years of age [7].

In the pediatric and adolescent age groups, BCCs usually occurs in the setting of a known genetic defect as Xeroderma Pigmentosum and Gorlin Goltz syndrome [8]. Moreover, in our patient, the BCCs were not present in sun-exposed areas and the surrounding area was not photodamaged.

Several publications have linked 19q defects to a higher risk of basal cell carcinoma. Defects in this gene could justify both the onset of multiple cancers at a young age and the DM1 [9, 10].

We cannot exclude with certainty that the above association is a coincidental finding. Further studies are needed to evaluate an associated risk; but we recommend skin examinations in patients with DM1, even at a young age.

References

1. Goolamali SI, Edmonds EV, Francis N, Bunker CB. Myotonic dystrophy and basal cell carcinomas: coincidence or true association? *Clin Exp Dermatol*. 2009 Oct;34(7):e370. [PMID:19489855].
2. Mueller CM, Hilbert JE, Martens W, Thornton CA, Moxley RT 3rd, Greene MH. Hypothesis: neoplasms in myotonic dystrophy. *Cancer Causes Control*. 2009 Dec;20(10):2009-20. [PMID:19642006].
3. Saponaro AE, Marini MA, Rossi GC, Casas JG. Multiple basal cell carcinomas in a patient with myotonic dystrophy type 1. *Int J Dermatol*. 2006 Jan;45(1):87-8. [PMID:16426388].
4. Itin PH, Laeng RH. Multiple pigmented basalioma of the scalp in a patient with Curschmann-Steinert myotonia dystrophica. Confirmation of a rare symptom constellation. *Hautarzt*. 2001 Mar;52(3):244-6. [PMID:11284072].
5. Azurdiá RM, Verbov JL. Myotonic dystrophy and basal cell carcinoma-a true association? *Br J Dermatol*. 1999 Nov;141(5):941-2. [PMID:10583193].
6. Stieler W, Plewig G. Multiple basaliomas in Curschmann-Steinert myotonia atrophica. *Hautarzt*. 1986 Apr;37(4):226-9. [PMID:3700107].

7. Zemtsov A. Association between basal, squamous cell carcinomas, dysplastic nevi and myotonic muscular dystrophy indicates an important role of RNA-binding proteins in development of human skin cancer. *Arch Dermatol Res.* 2010 Apr;302(3):169-70. [PMID:19902230].
8. Bañuls J, Botella R, Palau F, Ramón R, Díaz C, Payá A, Carnero L, Vergara G. Tissue and tumor mosaicism of the myotonin protein kinase gene trinucleotide repeat in a patient with multiple basal cell carcinomas associated with myotonic dystrophy. *J Am Acad Dermatol.* 2004 Feb;50(2 Suppl):S1-3. [PMID: 14726854].
9. Roudier-Pujol C, Auperin A, Nguyen T, Duvillard P, Benhamou E, Avril M. Basal cell carcinoma in young adults: not more aggressive than in older patients. *Dermatology.* 1999;199(2): 119-23. [PMID:10559576].
10. Castori M, Morrone A, Kanitakis J, Grammatico P. Genetic skin diseases predisposing to basal cell carcinoma. *Eur J Dermatol.* 2012 May-Jun;22(3):299-309. [PMID:22391625].
11. Yin J, Rockenbauer E, Hedayati M, Jacobsen NR, Vogel U, Grossman L, Bolund L, Nexø BA. Multiple single nucleotide polymorphisms on human chromosome 19q13.2-3 associate with risk of Basal cell carcinoma. *Cancer Epidemiol Biomarkers Prev.* 2002 Nov;11(11):1449-53. [PMID:12433725].
12. Rockenbauer E, Bendixen MH, Bukowy Z, Yin J, Jacobsen NR, Hedayati M, Vogel U, Grossman L, Bolund L, Nexø BA. Association of chromosome 19q13.2-3 haplotypes with basal cell carcinoma: tentative delineation of an involved region using data for single nucleotide polymorphisms in two cohorts. *Carcinogenesis.* 2002 Jul;23(7):1149-53. [PMID:12117772].