

UC Irvine

Journal of Education and Teaching in Emergency Medicine

Title

Post-Coital Sudden Cardiac Arrest Due to Non- Traumatic Subarachnoid Hemorrhage—A Case Report

Permalink

<https://escholarship.org/uc/item/0w25964r>

Journal

Journal of Education and Teaching in Emergency Medicine, 5(3)

Authors

Vong, Vinson
Costumbrado, John
Ng, Daniel
[et al.](#)

Publication Date

2020

DOI

10.5070/M553049146

Copyright Information

Copyright 2020 by the author(s). This work is made available under the terms of a Creative Commons Attribution License, available at <https://creativecommons.org/licenses/by/4.0/>

Peer reviewed

Post-Coital Sudden Cardiac Arrest Due to Non-Traumatic Subarachnoid Hemorrhage—A Case Report

Vinson Vong, MD*, John Costumbrado, MD, MPH*, Daniel Ng, MD* and Brandon Phong[^]

*Riverside Community Hospital/University of California Riverside, Department of Emergency Medicine, Riverside, CA

[^]University of California, Riverside School of Medicine, Riverside, CA

Correspondence should be addressed to John Costumbrado, MD, MPH at JohnChristian.Costumbrado@medsch.ucr.edu

Submitted: April 14, 2020; Accepted: June 17, 2020; Electronically Published: July 15, 2020; <https://doi.org/10.21980/J8663N>

Copyright: © 2020 Vong, et al. This is an open access article distributed in accordance with the terms of the Creative Commons Attribution (CC BY 4.0) License. See: <http://creativecommons.org/licenses/by/4.0/>

ABSTRACT:

Emergency medicine (EM) learners are taught to approach cardiac arrest algorithmically using Advanced Cardiac Life Support (ACLS) with particular emphasis on treatment. However, when treating patients in cardiac arrest it is important to maintain a broad differential of possible non-cardiac etiologies of the presenting symptoms.

A patient presented to the emergency department (ED) as a post-coital cardiac arrest with prehospital return of spontaneous circulation (ROSC). Electrocardiogram (ECG) suggested a possible coronary artery occlusion. Given the circumstances of the arrest, computed tomography (CT) of the head was performed which demonstrated a large subarachnoid hemorrhage (SAH). Emergent percutaneous coronary intervention (PCI) was deferred due to the alternative explanation for the ECG changes and the patient's instability. Her condition declined, and soon after the patient expired.

Patients with sudden cardiac arrest (SCA) due to SAH are unlikely to benefit from PCI, hindering a more appropriate workup and treatment.¹ When faced with patients presenting with SCA and relevant risk factors, it is important to avoid anchoring bias and consider that the ischemic changes on ECG may not be due to primary cardiac causes.

Topics: Subarachnoid hemorrhage, sudden cardiac arrest, pulseless electrical activity, ECG, CT.



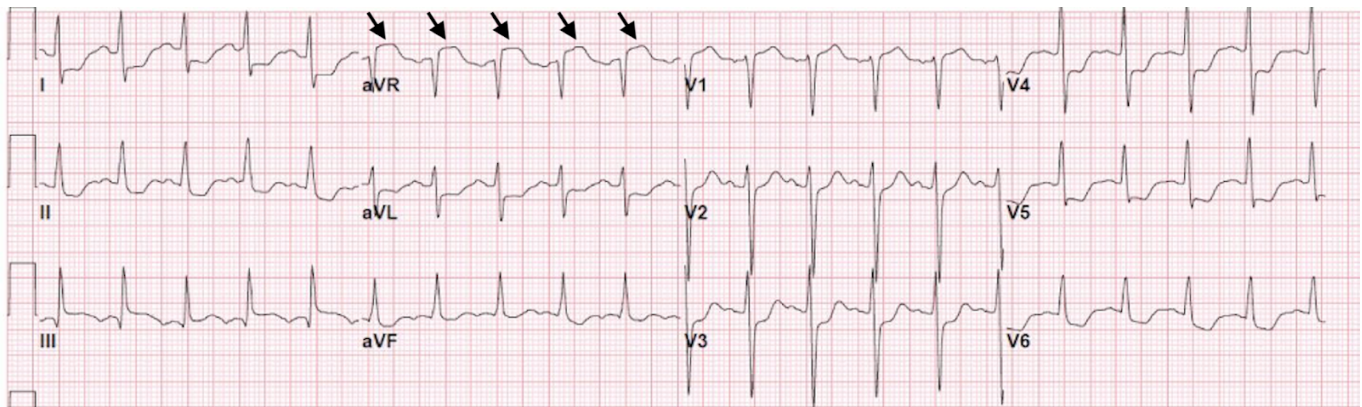

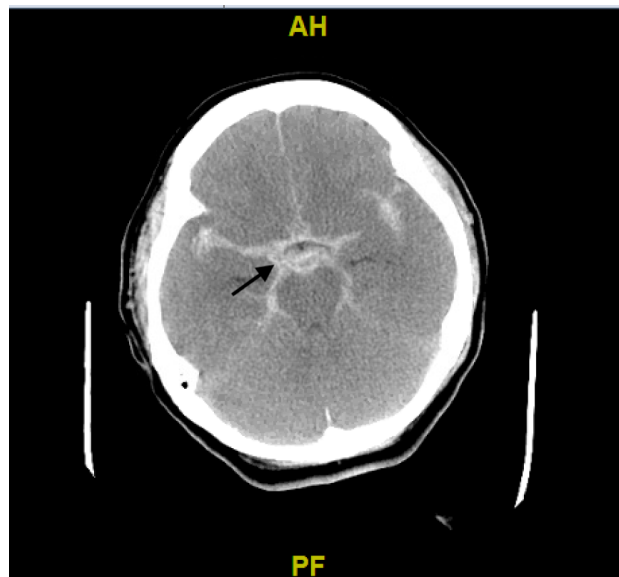

Introduction:

Sudden cardiac arrest (SCA) is the sudden cessation of cardiac function leading to failure of circulation, respiration, and consciousness. The standard intervention for SCA is Advanced Cardiac Life Support (ACLS), involving chest compressions, effective ventilations, and hemodynamic stabilization. Evaluation for reversible causes is also performed, including gathering medical history, physical examination, and diagnostics. While the majority of SCA are caused by underlying cardiac disease and arrhythmias, other etiologies include: electrolyte disturbances, drug intoxication, autonomic nervous system dysfunction, and acute intracranial events.²

Presenting concerns and clinical findings:

A 40-year-old female with a past medical history of hypertension was brought in by ambulance to the ED as an unwitnessed full arrest with prehospital ROSC. The patient was

showing after sexual intercourse when a family member heard the patient collapse in the bathroom. Emergency medical services (EMS) arrived and immediately initiated ACLS protocols. The cardiac monitor initially showed pulseless electrical activity (PEA). ROSC was achieved after 20 minutes of resuscitation with multiple rounds of intravenous epinephrine. The patient arrived to the ED, intubated, with a Glasgow Coma Scale (GCS) of 3 and fixed, dilated pupils.

Patient Course:

The patient presented to the ED after an episode of SCA and an ECG suggestive of possible myocardial infarction. The patient arrived intubated with a GCS of 3 and pupils fixed and dilated. Differentials including metabolic and toxicological etiologies were considered less likely given the patient's history, clinical presentation, and labs results. Due to the ECG findings in the context of a full arrest, Code STEMI was activated. After

discussing the case with interventional cardiology, the cardiac catheterization team was mobilized and preparations were made for emergent PCI; however, based on the post-coital presentation both the ED and cardiology teams agreed to rule out other etiologies for the SCA prior to going to the catheterization lab. Preparations were also made to start targeted temperature management due to the patient's poor neurologic condition after ROSC. A computerized tomography (CT) of the head was ordered to evaluate for possible intracranial hemorrhage and non-contrast CT head showed evidence of a large SAH, which was suspected to be the cause of the patient's cardiopulmonary arrest. PCI was deferred given the alternative diagnosis and concerns for the patient's stability as the patient became hypotensive requiring multiple vasopressors. Due to concerns that the SAH was due to a ruptured berry aneurysm, neurointerventional radiology (NIR) evaluated the patient. She was ultimately considered a poor candidate for intervention due to a Hunt & Hess Grade V classification SAH (presenting with deep coma, decerebrate posturing, and moribund appearance with approximately 90% mortality) and hemodynamic instability.³ The patient was admitted to the intensive care unit (ICU), where she ultimately expired.

Significant findings:

The electrocardiogram demonstrated sinus tachycardia with ST segment elevation in lead aVR (black arrows) and diffuse ST depressions concerning for possible ST elevation myocardial infarction (STEMI). Given the events reported and the patient's neurologic exam without sedation, non-contrast CT of the head was ordered; imaging showed evidence of a large subarachnoid hemorrhage, mostly at the level of the Circle of Willis (black arrow) concerning for an aneurysmal bleed as well as mild generalized white matter density suggestive of cerebral edema.

Discussion:

Aneurysmal subarachnoid hemorrhage (SAH) has an incidence of 7.9 per 100,000 person-years, and is typically caused by rupture of berry (saccular) aneurysms.⁴ Classic aneurysmal SAH is characterized by a sudden and severe headache, followed by loss of consciousness (LOC), nausea, vomiting, and meningeal irritation. Syncope and seizure are possible sequelae of SAH.⁵ Aneurysmal rupture can occur spontaneously but has also been associated with hypertensive emergencies, increased stress, straining, defecation, and sexual intercourse.⁶ Increases in blood pressure during intercourse may have had a role in this case. There is evidence that blood pressure may increase by 40-100 mm Hg systolic and 20-50 mm Hg diastolic during intercourse.⁷ In a study involving continuous monitoring of blood pressure during sexual activity in patients with

hypertension, mean systolic pressures over 200 mm Hg in both males and females were reported.⁸ It is thought that a disruption in autoregulation of cerebral vasculature contributes to this phenomenon and may increase the risk for SAH.⁷ Non-traumatic SAH has a mortality rate of 50% with greater than 10% of patients expiring before arriving to the hospital, 25% within 24 hours of onset, and 45% within 30 days.^{9,10} Management of SAH involves blood pressure optimization, addressing coagulopathies if present, decreasing risk for vasospasm with nimodipine, and neurointerventional procedures as indicated.

Myocardial injury can arise after SAH leading to elevated troponin levels, ECG changes, and echocardiography abnormalities.^{11,12} Hypoperfusion of the posterior hypothalamus during SAH leads to the release of catecholamines, triggering coronary vasospasm.¹³ While it is suggested that this catecholamine release contributes to the myocardial injury associated with SAH, the etiology is multifactorial and not fully understood.^{14,15} Additionally, increases in intracranial pressure (ICP) associated with SAH can lead to loss of brainstem function resulting in respiratory arrest and subsequent hypoxia. Hypoxia causes tissue to release endogenous adenosine, which can decrease cardiac inotropy, slow atrioventricular conduction, and diminish pacemaker automaticity.¹⁶ Significant increases in ICP can also lead to a Cushing Reflex with bradycardia and irregular respirations that may lead to cardiac arrest.¹⁷ SAH can also present with a non-shockable cardiac rhythm such as asystole and PEA, as in this case.^{10,18}

In this case, the patient presented after ROSC with an ECG that could be interpreted in different ways. ST segment elevation in aVR is associated with left main coronary artery (LMCA) disease, to the extent that it can be considered a STEMI equivalent warranting PCI.^{15,16} Alternatively, ST segment elevation in aVR with widespread ST segment depressions could represent global ischemia¹⁹, which may manifest alongside hypoxic brain injury after a period of cardiac arrest.²⁰ In patients with post-arrest SAH, however, ST segment elevations can be seen on ECG despite finding normal coronary vessels on angiography, suggesting that emergent PCI in these patients may be futile.^{1,2} According to a study, evaluating patients with STEMI presentation on ECG being referred for primary PCI, there was a 2.3% incidence of non-acute coronary syndrome (ACS) cases.²¹ Thus it is imperative to retain a broad differential and high clinical suspicion of non-ACS conditions to avoid anchoring bias.

References:

1. Park I, Kim YJ, Ahn S, Sohn CH, Seo DW, Kim WY. Subarachnoid hemorrhage mimicking ST-segment elevation myocardial infarction after return of spontaneous circulation. *Clin Exp Emerg Med.* 2015;2(4):260-263. doi:10.15441/ceem.15.012.
2. Lewandowski P. Subarachnoid haemorrhage imitating acute coronary syndrome as a cause of out-of-hospital cardiac arrest - case report. *Anaesthesiol Intensive Ther.* 2014;46(4):289-292. doi:10.5603/AIT.2014.0047.
3. Mooij JJA. Grading and decision-making in (aneurysmal) subarachnoid haemorrhage. *Interv Neuroradiol.* 2001;7(4):283-289. doi: 10.1177/159101990100700402.
4. Etminan N, Chang H, Hackenberg K, et al. Worldwide incidence of aneurysmal subarachnoid hemorrhage according to region, time period, blood pressure, and smoking prevalence in the population. *JAMA Neurol.* 2019;76(5):588-597. doi: 10.1001/jamaneurol.2019.0006.
5. Butzkueven H, Evans AH, Pitman A, et al. Onset seizures independently predict poor outcome after subarachnoid hemorrhage. *Neurology.* 2000;55(9):1315-1320. doi:10.1212/wnl.55.9.1315.
6. Dogan FS, Dogan A, Guneyssel O. Subarachnoid hemorrhage during sexual intercourse. *Pak J Med Sci.* 2012;28(4):726-728.
7. Abdullah HM, Khan UI, Tariq E, Omar M. A not so happy ending: coital cephalgia resulting from an acute non-traumatic intraparenchymal haemorrhage in a female with no comorbidities. *BMJ Case Rep.* 2019;12(5):e228872. doi:10.1136/bcr-2018-228872.
8. Mann S, Craig MW, Gould BA, Melville DI, Raftery EB. Coital blood pressure in hypertensives. Cephalgia, syncope, and the effects of beta-blockade. *Br Heart J.* 1982;47(1):84-89. doi: 10.1136/hrt.47.1.84.
9. van Gijn J, Kerr RS, Rinkel GJ. Subarachnoid haemorrhage. *Lancet Lond Engl.* 2007;369(9558):306-318. doi:10.1016/S0140-6736(07)60153-6.
10. Lee G-K, Hsieh Y-P, Hsu S-W, Lan S-J, Soni K. Value of ST-segment change in lead aVR in diagnosing left main disease in Non-ST-elevation acute coronary syndrome-A meta-analysis. *Ann Noninvasive Electrocardiol.* 2019: e12692. doi:10.1111/anec.12692.
11. van der Bilt IA, Hasan D, Vandertop WP, et al. Impact of cardiac complications on outcome after aneurysmal subarachnoid hemorrhage: a meta-analysis. *Neurology.* 2009;72(7):635-642. doi:10.1212/01.wnl.0000342471.07290.07.
12. Hravnak M, Frangiskakis JM, Crago EA, et al. Elevated cardiac troponin I and relationship to persistence of electrocardiographic and echocardiographic abnormalities after aneurysmal subarachnoid hemorrhage. *Stroke.* 2009;40(11):3478-3484. doi:10.1161/STROKEAHA.109.556753.
13. Wang TD, Wu CC, Lee YT. Myocardial stunning after cerebral infarction. *Int J Cardiol.* 1997;58(3):308-311. doi:10.1016/s0167-5273(96)02879-3.
14. Tung P, Kopelnik A, Banki N, et al. Predictors of neurocardiogenic injury after subarachnoid hemorrhage. *Stroke.* 2004;35(2):548-551. doi:10.1161/01.STR.0000114874.96688.54.
15. Callaway CW, Donnino MW, Fink EL, et al. Part 8: Post-cardiac arrest care: 2015 American Heart Association guidelines update for cardiopulmonary resuscitation and emergency cardiovascular care. *Circulation.* 2015;132(18 Suppl 2): S465-482. doi:10.1161/CIR.0000000000000262.
16. Zachariah, J, Stanich, JA, Braksick, SA, et al. Indicators of subarachnoid hemorrhage as a cause of sudden cardiac arrest. *Clin Pract Cases Emerg Med.* 2017;1(2):132-135. doi:10.5811/cpcem.2017.1.33061
17. Dinallo S, Waseem M. Cushing Reflex. In: StatPearls. Treasure Island (FL): StatPearls Publishing; 2020. <http://www.ncbi.nlm.nih.gov/books/NBK549801/>. Accessed March 26, 2020.
18. Hennings JR, Fesmire FM. A new electrocardiographic criteria [sic] for emergent reperfusion therapy. *Am J Emerg Med.* 2012;30(6):994-1000. doi:10.1016/j.ajem.2011.04.025.
19. Nikus KC, Sclarovsky S, Huhtala H, Niemelä K, Karhunen P, Eskola MJ. Electrocardiographic presentation of global ischemia in acute coronary syndrome predicts poor outcome. *Annals of Medicine.* 2012;44(5):494-502. doi:10.3109/07853890.2011.585345.
20. Heinz UE, Rollnik JD. Outcome and prognosis of hypoxic brain damage patients undergoing neurological early rehabilitation. *BMC Res Notes.* 2015;8. doi:10.1186/s13104-015-1175-z.
21. Gu YL, Svilaas T, van der Horst IC, Zijlstra F. Conditions mimicking acute ST-segment elevation myocardial infarction in patients referred for primary percutaneous coronary intervention. *Neth Heart J.* 2008;16(10):325-331.

This research was supported (in whole or in part) by HCA Healthcare and/or an HCA Healthcare affiliated entity. The views expressed in this publication represent those of the author(s) and do not necessarily represent the official views of HCA Healthcare or any of its affiliated entities.

