UC Irvine

Clinical Practice and Cases in Emergency Medicine

Title

Tubelight Adrenals in Diabetic Ketoacidosis

Permalink

https://escholarship.org/uc/item/0hs0g2wd

Journal

Clinical Practice and Cases in Emergency Medicine, 4(3)

Authors

Yadav, Prakrati Kumar, Akhilesh Mathur, Rohit et al.

Publication Date

2020

Copyright Information

Copyright 2020 by the author(s). This work is made available under the terms of a Creative Commons Attribution License, available at https://creativecommons.org/licenses/by/4.0/

Peer reviewed

Tubelight Adrenals in Diabetic Ketoacidosis

Prakrati Yadav, MBBS Akhilesh Kumar, PH, MBBS Rohit Mathur, MD Pawan Garg, MD Maya Gopalakrishnan, MD Mahendra Kumar Garg, MD All India Institute of Medical Sciences, Department of internal Medicine, Jodhpur, India

Section Editor: Christopher Sampson, MD

Submission history: Submitted April 14, 2020; Revision received May 21, 2020; Accepted June 1, 2020

Electronically published July 20, 2020

Full text available through open access at http://escholarship.org/uc/uciem_cpcem

DOI: 10.5811/cpcem.2020.6.47617

Case Presentation: We report a patient with the triad of diabetic ketoacidosis, hypertriglyceridemia, and acute pancreatitis associated with computed tomography hypoperfusion complex and adrenal hyperdensity on abdominal imaging – an association not previously reported in diabetic ketoacidosis.

Discussion: Presence of computed tomography hypoperfusion complex with hyperdense 'Tubelight adrenals' in a patient with diabetic ketoacidosis is associated with poor prognosis and thus serves to guide clinicians towards early and aggressive management. [Clin Pract Cases Emerg Med. 2020;4(3):482–484.]

Keywords: Diabetic ketoacidosis; acute pancreatitis; hypertriglyceridemia; CT hypoperfusion; tubelight adrenal.

CASE PRESENTATION

A 27-year-old male with type 1 diabetes who was poorly compliant with insulin therapy presented to our emergency department (ED) with severe abdominal pain. His records revealed

repeated ED visits for abdominal pain over the prior month. Based on laboratory findings the patient was diagnosed with diabetic ketoacidosis (DKA) (Table). Further evaluation demonstrated hypertriglyceridemia, elevated serum amylase, and elevated lipase.

Table. Laboratory values of patient with poorly controlled diabetes type 1 at presentation.

Lab parameter	Value	Reference range
Blood glucose	442 mg/dl (25.08 mmol/L)	Below 200 mg/dl (Below 11.1 mmol/L)
Glycated hemoglobin (HbA1C)	11.4%	4.0-6.2%
Total leukocyte count with differentials	17.37 x 10 3/µL (N:79%, L:17 % M:3.2%)	< 11.0 x 103/ μL
Serum amylase	440 U/L	28-100 U/L
Serum lipase	1520 U/L	< 67 U/L
Serum cholesterol	770 mg/dl	Desirable: <200 mg/dL
Serum triglyceride	8210 mg/dl.	Normal: <150 mg/dL
Blood urea	20 mg/dL (7.14 mmol/L)	17–43 mg/dL
Serum creatinine	1.0 mg/dL (88.4µmol/L)	Male : 0.67–1.17 mg/dL Female : 0.51-0.95 mg/dL
рН	6.67	7.350- 7.450
Serum bicarbonate	7.8 mmol/L	22-29 mmol/L
Anion gap	14	12 + 4
Urinary ketones	4+	Negative
Serum calcium	6.3 mg/dL (1.58 mmol/L)	8.8-10.6 mg/dL

mg, milligram; dL, deciliter; mmol, millimole; L, liter; μL, microliter; N, neutrophils; L, lymphocytes; M, monocytes; U, units; μmol, micromole.

Computed tomography (CT) with intravenous contrast showed findings consistent with acute pancreatitis as well as enhancing bilateral adrenal glands with mucosal hyperenhancement of bowel loops and narrow caliber of abdominal aorta with imperceptible inferior vena cava, suggesting hypoperfusion complex (Image). Despite aggressive management, the patient developed hypovolemic shock, metabolic acidosis worsened, and sensorium deteriorated. An abdominal drain was placed and he was intubated, mechanically ventilated, and subsequently managed in the intensive care setting. The patient expired the next day.

DISCUSSION

The triad of diabetic ketoacidosis, hyperlipidaemia, and acute pancreatitis is important as it leads to profound hypovolemia comparable to post-traumatic shock, which leads to characteristic hypoperfusion complex on CT. In 1987 Taylor et al first described CT hypoperfusion complex in three children with post-traumatic shock with dilated bowel, enhancing bowel walls, pancreas, kidneys, aorta and inferior vena cava. Hyperdensity of normal-sized adrenal gland was later added to this complex by Sivit et al in paediatric patients who had sustained blunt abdominal trauma.

The finding of adrenal hyperdensity, which we describe as "tubelight adrenal sign" [fluorescent-tube shaped] in our patient as a part of CT hypoperfusion complex is unique as it has not been reported in the setting of DKA and is associated with increased mortality. Early imaging for diagnosis of pancreatitis

CPC-EM Capsule

What do we already know about this clinical entity?

Diabetic ketoacidosis when associated with acute pancreatitis and hypertriglyceridemia results in profound hypovolemic shock. Computed tomography (CT) finding in such patients corresponds to post-traumatic shock known as 'CT hypoperfusion complex.'

What is the major impact of the image(s)?

Profound hypovolemia may result in CT hypoperfusion complex and hyperdense adrenal, or "tubelight" (fluorescent tube-shaped) adrenals." This CT finding indicates poor prognosis.

How might this improve emergency medicine practice?

Presence of this finding may guide physicians toward early and aggressive fluid management in these patients.

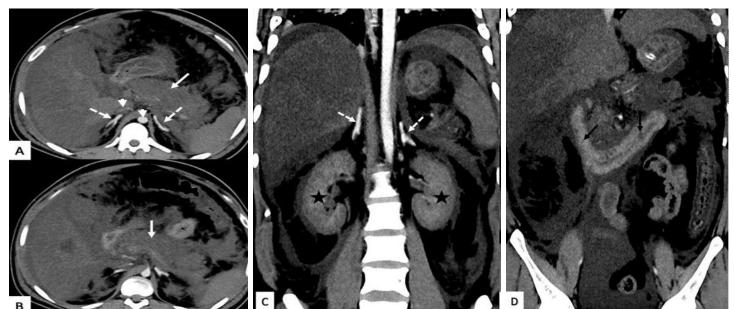

Image. Contrast-enhanced computed tomography abdomen axial (A, B) and coronal (C, D) images showing diffuse pancreatic necrosis (white arrow) with significant peripancreatic inflammation. Intense enhancing bilateral adrenal glands (dashed arrow) with mucosal hyperenhancement of small bowel loops (black arrow) and gross ascites are visible. The short white arrow indicates narrow caliber of abdominal aorta with imperceptible inferior vena cava. Bilateral kidneys (asterisks) are heterogeneously enhancing with perinephric fat stranding likely due to diabetic nephropathy.

and associated CT hypoperfusion complex with hyperdense tubelight adrenals can aid in guiding treatment and prognosis in these patients. Presence of tubelight adrenal sign on CT must alert the clinicians to possible adverse outcome and these patients should be initiated with early and aggressive fluid therapy.

The authors attest that their institution requires neither Institutional Review Board approval, nor patient consent for publication of this image in emergency medicine. Documentation on file.

Address for Correspondence: Prakrati Yadav, MBBS, All India Institute of Medical Sciences, Department of Medicine, AIIMS Jodhpur, Rajasathan, India 342005. Email: prakrati.yadav.2@gmail.com.

Conflicts of Interest: By the CPC-EM article submission agreement, all authors are required to disclose all affiliations, funding sources and financial or management relationships that could be perceived as potential sources of bias. The authors disclosed none.

Copyright: © 2020 Yadev et al. This is an open access article distributed in accordance with the terms of the Creative Commons Attribution (<u>CC BY 4.0</u>) License. See: http://creativecommons.org/licenses/by/4.0/

REFERENCES

- Simons-Linares CR, Jang S, Sanaka M, et al. The triad of diabetes ketoacidosis, hypertriglyceridemia and acute pancreatitis. How does it affect mortality and morbidity? A 10-year analysis of the National Inpatient Sample. *Medicine (Baltimore)*. 2019;98(7):e14378.
- 2. Taylor GA, Fallat ME, Eichelberger MR. Hypovolemic shock in children:
- abdominal CT manifestations. Radiology. 1987;164(2):479-81.
- Sivit CJ, Taylor GA, Bulas DI, et al. Posttraumatic shock in children: CT findings associated with hemodynamic instability. *Radiology*. 1992;182(3):723-6.